



Case Report Detection of *Helicobacter pylori* from Extracted Teeth of a Patient with Idiopathic Thrombocytopenic Purpura

Masakazu Hamada ¹, Ryota Nomura ^{2,3,*}, Saaya Matayoshi ², Yuko Ogaya ², Hiroyasu Kameyama ¹, Narikazu Uzawa ¹ and Kazuhiko Nakano ²

- ¹ Department of Oral and Maxillofacial Surgery II, Osaka University Graduate School of Dentistry, Osaka 565-0871, Japan
- ² Department of Pediatric Dentistry, Osaka University Graduate School of Dentistry, Osaka 565-0871, Japan
 ³ Department of Pediatric Dentistry, Hiroshima University Graduate School of Biomedical and Health Sciences, Hiroshima 734-8553, Japan
- * Correspondence: rnomura@hiroshima-u.ac.jp; Tel.: +81-82-257-5695

Abstract: Immune thrombocytopenic purpura (ITP) is an autoimmune disease characterized by isolated cryptogenic thrombocytopenia due to a transient or persistent reduction in platelet count. Many patients with ITP have shown improved platelet count after *Helicobacter pylori* eradication therapy. However, there have been no studies regarding *H. pylori* in the oral cavity of patients with ITP. Here, we describe a patient with ITP whose oral samples exhibited *H. pylori*. A 64-year-old woman with ITP came to our hospital with chief complaints that required oral surgery, including tooth extraction and cystectomy. Bacterial DNA from *H. pylori* was confirmed on the extracted tooth, but was not detected in the saliva taken at the time. Bacterial DNA from *H. pylori* was detected on the suture around the extraction socket, which was removed at 10 days post-operation. However, *H. pylori* DNA was not detected in other oral samples at 10 or 30 days post-operation. A urea breath test was carried out in the gastrointestinal clinic at 60 days post-operation, which revealed no presence of *H. pylori* in the gastrointestinal tract. These results suggest that teeth with severe bacterial infections may be a potential reservoir of *H. pylori* for patients with ITP.

Keywords: immune thrombocytopenic purpura; *H. pylori*; oral surgery; molecular biological analysis; extracted tooth

1. Introduction

Immune thrombocytopenic purpura (also known as idiopathic thrombocytopenic purpura; ITP) is an autoimmune disease characterized by isolated thrombocytopenia with fewer than 100,000/ μ L platelets due to a transient or persistent reduction in platelet count [1]. Although ITP is presumably caused by the autoimmune destruction of platelets in the spleen, the detailed mechanism underlying this phenomenon remains unknown. When the platelet count falls below 50,000/ μ L due to ITP, bleeding may be evident [2]. Furthermore, when the platelet count drops to less than 10,000/ μ L, severe bleeding symptoms such as oral bleeding, hematuria, and intracranial hemorrhage may occur [3–7]. When these symptoms develop, corticosteroids, high-dose gamma-globulin therapy, platelet infusion, and splenectomy should be considered [3,8].

Helicobacter pylori is a Gram-negative microaerophilic human gastric pathogen with strong urease activity and a helical structure [9]. *H. pylori* infection, which causes chronic gastritis, peptic ulcer disease and gastric cancer [9], can be diagnosed via the histological detection of bacteria in gastric biopsies, urea breath test and stool antigen test [10].

Associations between *H. pylori* and extragastric diseases, such as neurological diseases, respiratory diseases, and hematologic diseases, have been previously reported [11,12]. In 1998, it was reported that the number of platelets increased in patients with ITP after the eradication of *H. pylori* [13]. In addition, studies focusing on the relationship between ITP



Citation: Hamada, M.; Nomura, R.; Matayoshi, S.; Ogaya, Y.; Kameyama, H.; Uzawa, N.; Nakano, K. Detection of *Helicobacter pylori* from Extracted Teeth of a Patient with Idiopathic Thrombocytopenic Purpura. *Microorganisms* 2022, *10*, 2285. https://doi.org/10.3390/ microorganisms10112285

Academic Editors: Sangita Phadtare and Antonella d'Arminio Monforte

Received: 3 August 2022 Accepted: 9 November 2022 Published: 17 November 2022

Publisher's Note: MDPI stays neutral with regard to jurisdictional claims in published maps and institutional affiliations.



Copyright: © 2022 by the authors. Licensee MDPI, Basel, Switzerland. This article is an open access article distributed under the terms and conditions of the Creative Commons Attribution (CC BY) license (https:// creativecommons.org/licenses/by/ 4.0/). and *H. pylori* infection have been reported in recent years [14,15], and the eradication of *H. pylori* is regarded as an effective treatment for ITP [14,15]. Examination of *H. pylori* in gastric infections in patients with ITP is typically performed by non-invasive tests such as the urea breath test and stool antigen test; invasive tests (e.g., endoscopic biopsy) are not recommended due to the difficulty involved in maintaining hemostasis [16].

H. pylori was previously classified as a *Campylobacter* species, which are known to be major periodontopathic bacteria [9]. Therefore, the oral cavity is a possible route of *H. pylori* infection, and a potential reservoir for the bacteria [17]. There are approximately 700 bacterial species in the oral cavity, and it is not possible to specifically detect *H. pylori* from the oral cavity by the same methods used to detect *H. pylori* from gastric tissue. To detect *H. pylori* in the oral cavity, molecular microbiological analyses such as polymerase chain reaction (PCR) have been widely used [18].

The detection rate of *H. pylori* by PCR from the oral cavity has been reported to be 0–100% [19], and it is not easy to identify the actual infection rate. To overcome the difficulty of detecting *H. pylori* from oral specimens, we designed a novel primer set based on the whole-genome information of about 50 *H. pylori* strains in our database [20,21]. Among the entire genome of *H. pylori*, 16S rRNA, *vacA*, *cagA*, *glmM* (*ureC*), and *ureA* have been used frequently for *H. pylori* detection by PCR [22–26]. We searched for homology between all *H. pylori* in each of these genes. As a result, only *ureA* had six consecutive sequences of 20 or more bases conserved in the approximately 50 *H. pylori* strains [20], and we selected some of these regions as primer sets for *H. pylori* detection.

Although molecular biological analysis is used as a tool for diagnosis of *H. pylori* infection in the oral cavity, there have been no published studies regarding *H. pylori* detection in oral samples taken from patients with ITP. In the present report, we describe the detection of *H. pylori* in the oral cavity of a patient with ITP who underwent oral surgery comprising tooth extraction and cystectomy.

2. Materials and Methods

2.1. Ethics Statement

This study was conducted in full adherence to the Declaration of Helsinki. This study protocol was approved by the Ethics Committee of Osaka University Graduate School of Dentistry (approval: H27-E17-1). Written consent to participate in this study was obtained from the subject patient. The patient first came to our clinic on 19 October 2017, underwent surgery on 13 December 2017, and the consultation at our clinic was completed on 12 January 2018.

2.2. DNA Extraction

Bacterial DNA was extracted using previously described methods [20]. Briefly, oral specimens were resuspended in 250 μ L of 10 mM Tris-HCl (pH 8.0) containing 100 mM NaCl and 1 mM EDTA. The cells were collected using centrifugation and lysed in 600 μ L of Cell Lysis Solution (Qiagen, Düsseldorf, Germany) and incubated at 80 °C for 5 min, followed by the addition of 3 μ L of RNase A (10 mg/mL; Qiagen) and incubation at 37 °C for 30 min. Protein Precipitation Solution (Qiagen) was added, vigorously vortexed for 20 s, and then centrifuged at 10,000 × g for 3 min. The supernatant was combined with 600 μ L of isopropanol (Wako Pure Chemical Industries, Tokyo, Japan) and centrifuged. The precipitate was then resuspended in 70% ethanol (Wako Pure Chemical Industries), centrifuged, combined with 100 μ L of TE buffer (10 mM Tris-HCl, 1 mM EDTA [pH 8.0]), and used as bacterial DNA for the PCR method.

2.3. PCR Detection of Bacteria

We previously searched the whole-genome sequences of about 50 *H. pylori* strains in a database to construct a PCR method to detect *H. pylori* from oral specimens with high sensitivity and specificity [20]. We found that more than 20 nucleotides of sequences were consecutively conserved in all *H. pylori* strains at multiple locations in the *ureA* gene. We designed primer sets for *H. pylori* detection using some of these sequences in the *ureA* gene (Table 1).

Table 1. H. pylori detection primers.

Primer	Sequence (5'-3')	Size (bp)	References
First step PCR ureA-aF	ATG AAA CTC ACC CCA AAA GA	488	[21]
ureA-bR	CCG AAA GTT TTT TCT CTG TCA AAG TCT A	400	[21]
Second step PCR <i>ureA-</i> bF <i>ureA-</i> aR	AAA CGC AAA GAA AAA GGC ATT AA TTC ACT TCA AAG AAA TGG AAG TGT GA	383	[21]

PCR with either of these forward and reverse primer combinations detected $10^2 - 10^3$ colony forming units (CFU) of *H. pylori* [21]. To further improve the detection sensitivity, we developed a nested PCR method. In the nested PCR, the first-step PCR for *H. pylori* detection was performed using primers *ureA*-aF and *ureA*-bR, and the second-step PCR (nested PCR) using primers *ureA*-bF and *ureA*-aR (Figure 1).

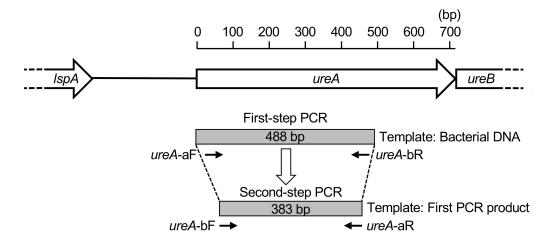

Figure 1. Schematic diagram of positions of the designed primers for Helicobacter pylori detection.

For the first-step PCR, 2 μ L of bacterial DNA extracted from oral samples was used in a 20 μ L reaction. For the second-step PCR, 1 μ L of the first-step PCR amplification product was used as a template for the reaction in a total volume of 20 μ L. Both the first and second steps of nested PCR were performed as described previously, using TaKaRa Ex *Taq* polymerase (Takara Bio. Inc., Otsu, Japan) [21]. During each nested PCR reaction, sterile distilled water was used in place of bacterial DNA as a negative control to ensure that no false positive reactions occurred. PCR amplification was performed with the following cycling parameters: initial denaturation at 95 °C for 4 min, followed by 30 amplification cycles (95 °C for 30 s, 55 °C for 30 s, and 72 °C for 30 s), and a final extension at 72 °C for 7 min. The amplicon size of the first-step PCR product was 488 bp and the amplicon size of the second-step PCR product was 383 bp [21].

3. Case Report

A 64-year-old woman with ITP was presented to the Department of Oral and Maxillofacial Surgery at Osaka University Dental Hospital for tooth extraction and cystectomy due to a radicular cyst. She had been diagnosed with ITP in the Department of Hematology three years prior. The patient's platelet count was stable at approximately $30-50 \times 10^3/\mu$ L (Figure 2); thus, the hematologist considered her to be at low risk of hemorrhagic diathesis, and she received a routine dental check-up.

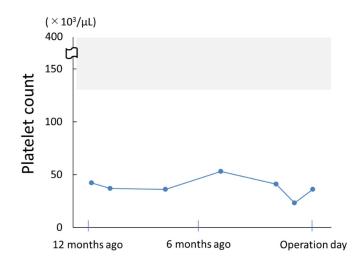

Figure 2. Platelet counts in the year leading up to the surgery. The gray color indicates the standard value for healthy subjects.

In an intraoral examination, temporary sealing with cement was observed on the right mandibular first molar (Figure 3). Although intraoral examination showed no obvious gingival swelling around the roots of the right mandibular molar region, panoramic radiography showed a cystic lesion around the root apices of the right mandibular first molar (Figure 4A–C). Therefore, we selected tooth extraction and cystectomy as treatment. Although the patient's preoperative platelet count was $36 \times 10^3/\mu$ L (Table 2), which is below the normal range, we performed the tooth extraction and cystectomy under intravenous sedation without platelet transfusion on the basis of the hematologist's opinion that the patient was at low risk of hemorrhagic diathesis (Figure 4D). No abnormal bleeding was observed in the socket, and the operative site was packed with Surgicel[®] (Ethicon Inc., New Brunswick, NJ, USA) and suture; a splint was then placed for hemostasis. The patient received 1 g of cefazolin intravenously during tooth extraction and 100 mg of cefditoren pivoxil, three times a day after each meal, for three days after tooth extraction. The patient did not use an antimicrobial mouthwash such as chlorhexidine after tooth extraction.

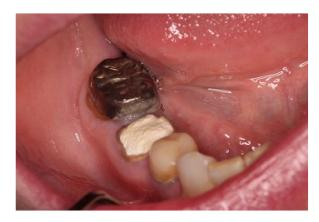

Figure 3. Intraoral photographs taken at the first visit to our hospital. The first molar was temporarily sealed with cement.

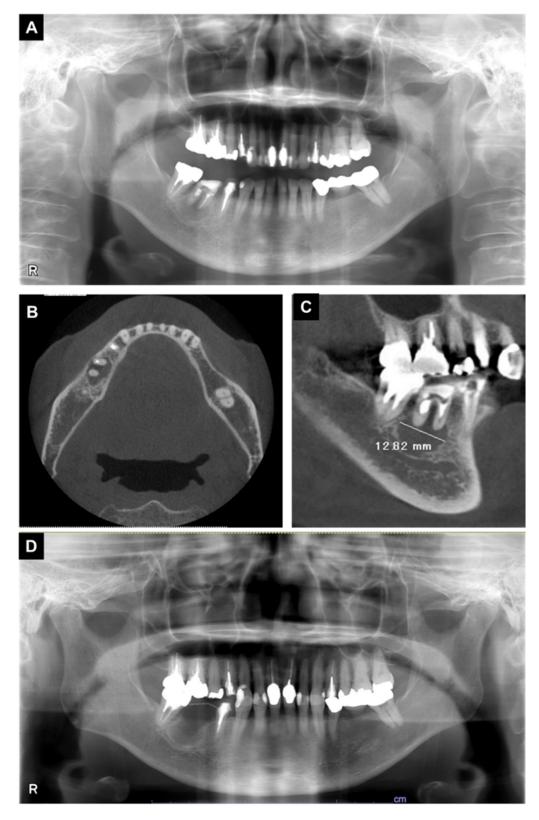

Figure 4. X-ray examination findings during the initial visit. (**A**) Panoramic radiography; (**B**,**C**) computed tomography images. Radiolucent findings were observed at the root apex of the first molar. (**D**) Panoramic radiography images after surgery.

Item	Abbreviation	Value	Standard Value
Red blood cell count	RBC	$4.5 imes10^6/\mu\mathrm{L}$	$3.8 - 4.8 imes 10^6 / \mu L$
White blood cell count	WBC	$4.1 imes 10^3 / \mu L$	$4.0-9.0 \times 10^3/\mu L$
Platelet count	Plt	$36 \times 10^3 / \mu L$	$130-400 \times 10^{3}/\mu L$
Hemoglobin	Hb	13.1 g/dL	12.0–16.0 g/dL
Activated partial thromboplastin time	APTT	28.6 s	22.0–39.0 s
Prothrombin time	PT (s)	12.7 s	10.0–13.0 s
Prothrombin time activity	PT (%)	89.10%	80.0-120.0%
Prothrombin time-international normalized ratio	PT-INR	1.1	1.0 ± 0.15

Table 2. Results of the preoperative blood analysis.

To analyze whether *H. pylori* was present in the patient's oral cavity, samples of the extracted tooth were taken intra-operatively with the patient's consent (Figure 5). In addition, 1 mL of unstimulated saliva was collected in sterile plastic tubes intra-operatively and post-operatively (after 10 and 30 days). A suture and splint were included in the analysis; these were removed at 10 days post-operation. Finally, dental plaque samples were taken from four teeth (upper left second premolar, lower left second premolar, lower right second premolar, and lower right second molar) during a follow-up visit at 30 days post-operation. The patient was not given any restrictions such as brushing their teeth or eating before the collection of oral samples.

Days after a tooth extraction and cystectomy

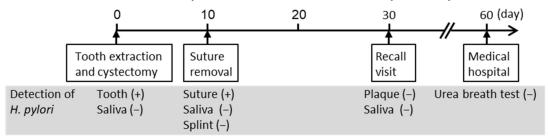

Figure 5. Timeline of the present case after tooth extraction and cystectomy.

The first-step PCR did not detect *H. pylori* DNA in the oral specimens. the second-step PCR detected *H. pylori* DNA on the extracted teeth, but not in the saliva taken intraoperatively (Figure 6). In addition, the second-step PCR detected *H. pylori* on the suture used at the extracted tooth site, which was removed from the site 10 days post-operation, whereas *H. pylori* was not detected in saliva or on the splint taken on the same day. Moreover, *H. pylori* was not detected in dental plaque samples from four teeth or in saliva samples taken 30 days post-operation. The bands obtained by the nested PCR method were sequenced using previously described methods [21,27], and were confirmed to correspond to *H. pylori* genes.

Based on these results, we referred the patient to a gastroenterologist to examine the presence of *H. pylori* in the gastrointestinal tract. On day 60 post-operation, the gastroenterologist performed a urea breath test using urea labeled with ¹³C, which returned a negative result for *H. pylori*.

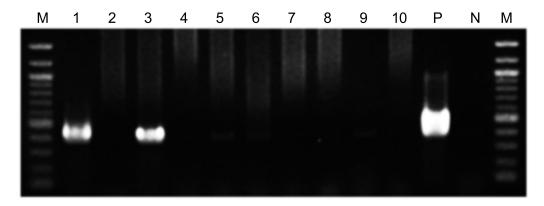

Figure 6. Detection of *Helicobacter pylori* in oral samples. Polymerase chain reaction results showing the second-step PCR assay using *ureA*-bF and *ureA*-aR primer sets for detection of *H. pylori* in oral samples. Lanes: 1, extracted tooth; 2, saliva taken immediately pre-operation; 3, suture taken 10 days post-operation; 4, saliva taken 10 days post-operation; 5, splint taken 10 days post-operation; 6, dental plaque (upper left second premolar) taken 30 days post-operation; 7, dental plaque (lower left second premolar) taken 30 days post-operation; 9, dental plaque (lower right second molar) taken 30 days post-operation; 10, saliva taken 30 days post-operation; 9, dental plaque (lower right second molar) taken 30 days post-operation; 10, saliva taken 30 days post-operation; P (positive control), *H. pylori* ATCC 43504; N (negative control), sterile water; M, 100-bp DNA ladder.

During the follow-up at our hospital, one-month post-operative panoramic radiography showed no problems (Figure 7). A family dentist performed subsequent prosthetic treatment and follow-up. More than four years have passed since the tooth extraction, and there have been no visits to our clinic due to post-operative problems.

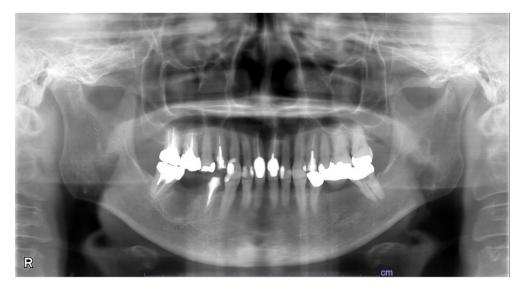

Figure 7. A panoramic radiography image taken during the one-month follow-up period after surgery.

4. Discussion

An association between ITP and *H. pylori* infection was first reported in 1998 [13]. Within the past 20 years, a large number of studies have demonstrated that *H. pylori* is an etiological factor in the onset of ITP [14,15]. Platelet count was reported to be significantly increased by 3.5–4.2-fold after *H. pylori* eradication therapy in patients with ITP [14,15]. However, all prior studies were focused on the relationship between ITP and *H. pylori* infection in gastric tissues. Therefore, we examined whether *H. pylori* was present in the oral cavity of a patient with ITP.

We investigated the distribution of *H. pylori* in oral samples from the patient, such as saliva and the extracted tooth. Detection of *H. pylori* in these oral samples was performed by nested PCR using *H. pylori* detection primer sets targeting the *ureA* gene, as in our previous study [20]. Nested PCR showed *H. pylori* DNA on the extracted tooth, but not in saliva taken intra-operatively. In addition, saliva samples taken at 10 and 30 days post-operation were negative for *H. pylori*, as were dental plaque samples taken from four different teeth at 30 days post-operation. However, *H. pylori* DNA was detected on a suture used in the extraction socket, which was removed at 10 days post-operation. These results indicate that *H. pylori* was localized to the extracted tooth but was not present in saliva or on most other oral surfaces.

The diagnosis of *H. pylori* infection includes bacterial culture, urea breath test, urease test, histology, and serology results [28]. However, *H. pylori* detection methods are generally designed to detect *H. pylori* from gastric tissues, and cannot detect *H. pylori* in the oral cavity, where about 700 bacterial species exist [20]. Therefore, molecular biological analyses such as PCR, real-time PCR, and nested PCR methods are widely used to detect H. pylori in the oral cavity [20]. Even using these molecular biological methods, it is difficult to detect *H. pylori* accurately and sensitively from the oral cavity [20,21]. We previously examined various detection methods that were less likely to produce false-positive results [20,21]. As a result, we confirmed that the nested PCR method specifically detected only *H. pylori*, and did not detect closely related species including H. felis or H. pullorum, demonstrating that the incidence of false positives was extremely low. The nested PCR method also has high sensitivity for the detection of H. pylori; as few as 1-10 CFU were detected, even in the presence of other oral bacteria and in oral tissues from oral specimens [21]. Therefore, more than 1–10 CFU of *H. pylori* were present in the extracted tooth and sutures of the ITP patient. The nested PCR method used in the present study detected *H. pylori* in oral specimens including the saliva, dental plaque, extracted teeth, and inflamed dental pulp [29–31].

Recently, it was reported that a unique oral microbiome forms in subjects under special systemic conditions including disease or congenital anomalies [32]. Furthermore, the oral conditions of individuals in many developing countries in Asia are worse than those in Japan [33,34]. The unique oral environment greatly influences *H. pylori* colonization in the oral cavity. For example, the association between periodontal disease and oral H. pylori infection has attracted attention. H. pylori colonize in periodontal pockets formed by periodontal disease [35], and periodontal treatment reduces H. pylori reinfection into the stomach [36]. H. pylori and Porphyromonas gingivalis, a major periodontopathic bacteria, are often detected together in the oral cavity [37]. *H. pylori* is also more likely to be detected in the presence of a specific periodontopathic bacterial group called the red complex (Porphyromonas gingivalis, Treponema denticola, and Tannerella forsythia) and less likely to be detected in the presence of the orange complex (Prevotella intermedia, Prevotella nigrescens, and Campylobacter rectus) or green complex (Capnocytophaga ochracea, Capnocytophaga sputigena, and *Eikenella corrodens*) [37]. In the present case report, *H. pylori* colonized the cystic lesion around the root apices of an ITP patient, and the specific environment or oral bacterial species present in the lesion may be involved in the colonization of *H. pylori*. These results suggest that the prevention of dental disease is essential in controlling *H. pylori* colonization.

Table 3 summarizes all of the studies that have used the same nested PCR method for *H. pylori* detection as used in this study. Among those papers, the oral specimen with the highest *H. pylori* detection rate was the inflamed dental pulp, with a positivity rate of 38.9% [21]. In contrast, in the other papers, the *H. pylori* detection rate from dental pulp ranged from 2.6% to 12.0% [31,37], and that from extracted teeth ranged from 9.2% to 17.9% [29,37]. The lower detection rate of *H. pylori* in these pulps and extracted teeth than in the inflamed dental pulp may be due to the inclusion of teeth with periodontal diseases that did not develop pulpal infection. In our case report, a panoramic X-ray finding showed no alveolar bone resorption, and the cause of the radicular cyst may be reinfection of the pulp that had undergone root canal treatment. Therefore, preventing the development of dental caries-induced inflamed pulp is crucial, as it could serve as a reservoir for *H. pylori* in ITP.

Table 3. Previous studies of *H. pylori* detected in the oral cavity, by the same nested PCR method as used in this study.

Study No.	Oral Specimen	Number of Subjects (Age)	History of Gastrointestinal Disease	Detection Rates of <i>H. pylori</i>	References
1	Inflamed dental pulp	n = 131 (1–19 years)	Unknown	38.90%	[21]
2	Dental plaque (Extracted tooth) Saliva	n = 87 (20–83 years; mean 45.6 years)	Digestive diseases (n = 16)	9.20% 14.90%	[29]
3	Dental pulp Dental plaque Saliva	n = 192 (mean 58.6 years)	Urine antibody test positive (n = 25)	12.00% 1.00% 0%	[31]
4	Dental plaque Saliva	n = 1 (29 years)	Stomachache and Urine antibody test positive	100% 100%	[30]
5	Dental pulp Dental plaque (Extracted tooth) Saliva	n = 39 (16–70 years; mean 35.3 years)	Previous <i>H. pylori</i> infection in gastric tissue (n = 4)	2.60% 17.90% 5.10%	[37]

In the nested PCR used in this study, *H. pylori* DNA was not detected in all oral specimens in the first-step PCR. In the second-step PCR, *H. pylori* DNA was detected in the extracted tooth and in the sutures used at the tooth extraction site on the 10th post-operative day. In a study using inflamed pulp from 131 subjects, the detection rate of *H. pylori* in first-step PCR was 3.1% [21]. In contrast, the detection rate of *H. pylori* in second-step PCR using identical specimens was 38.9% [21]—significantly higher than that in first-step PCR. These results suggest that oral lesions mainly contain enough *H. pylori* to be detected by second-step PCR but not by first-step PCR.

The oral cavity is a possible reservoir for *H. pylori*, and thus plays a crucial role in both *H. pylori* transmission and gastric infection [38]. In the present case, the patient completed a urea breath test after tooth extraction, which revealed that no *H. pylori* was present in the gastrointestinal tract. *H. pylori* may not have been detected in the gastrointestinal tract because it was present only in a limited portion of the extracted tooth, and was not present in the gastrointestinal tract before the tooth extraction. Conversely, *H. pylori* may have been present in both the extracted tooth and the gastrointestinal tract; thus, *H. pylori* was eliminated by extraction of the tooth that constituted a reservoir for bacterial colonization. If possible, a urea breath test should have been performed before tooth extraction to demonstrate the presence of *H. pylori* in the gastric tissue. In future studies, a larger number of patients with ITP should be analyzed, focusing on the presence of *H. pylori* from the oral cavity leads to its eradication from the gastrointestinal tract.

We prescribed 1 g of cefazolin intravenously during tooth extraction and 100 mg of cefditoren pivoxil, three times a day after each meal, for three days after tooth extraction. The main purpose of antibiotic administration after tooth extraction is to prevent infection. However, β -lactam antibiotics such as cefazolin and cefditoren pivoxil are also used to eradicate *H. pylori* [30], and they may be effective at eradicating *H. pylori* remaining in the tooth extraction sockets.

This study had some limitations. First, our data have only highlighted a simple casual relationship between oral *H. pylori* and ITP. To clarify the many unknown factors involved, a longer follow-up of a large number of patients is required to determine the association

between *H. pylori* in the oral cavity and a clinical improvement in ITP. We should monitor changes in patient condition after the removal of *H. pylori*, including improved clinical findings of ITP and reinfection of *H. pylori*. In addition, the relationship between *H. pylori* in the oral cavity and that in the gastric tissues needs to be clarified. Second, since the subject had no subjective symptoms in the digestive system and her platelets were decreased, the subject requested a urea breath test, which is a non-invasive and simple test. However, if possible, a definitive diagnosis should be performed by culture tests for *H. pylori* using tissue samples from gastroscopy. In addition, antibody testing and histopathologic analysis of *H. pylori* should be performed. Third, since our treatment was completed after tooth extraction, we only had information on platelet count significantly increases in ITP patients 6 months after eradication treatment [14,15]. Therefore, data on platelet count should be collected for at least 6 months, even after removal of *H. pylori* in the oral cavity.

5. Conclusions

H. pylori DNA was detected in the oral cavity, localized around the extracted tooth of a patient with ITP. Although the causal relationship between the oral detection of *H. pylori* and ITP is still unknown, teeth with severe bacterial infections, such as radicular cysts, are potential reservoirs of *H. pylori*. Based on these findings, dental treatment or oral care that leads to the eradication or reduction of *H. pylori* from the oral cavity is recommend in patients with diseases such as ITP.

Author Contributions: M.H. and R.N. designed the study and wrote the initial draft of the manuscript under the supervision of N.U.; K.N., M.H., R.N., S.M., Y.O. and H.K. contributed to the analysis and interpretation of data and assisted in the preparation of the manuscript. All authors have read and agreed to the published version of the manuscript.

Funding: This work was supported by the Japan Society for the Promotion of Science (JSPS) KAK-ENHI Grant Number 18K17252 and 21K10184.

Data Availability Statement: Not applicable.

Acknowledgments: We thank Rewa Yanagisawa, Department of Pediatric Dentistry, Osaka University Graduate School of Dentistry, for technical support with molecular analyses.

Conflicts of Interest: The authors declare no conflict of interest.

References

- Rodeghiero, F.; Stasi, R.; Gernsheimer, T.; Michel, M.; Provan, D.; Arnold, D.M.; Bussel, J.B.; Cines, D.B.; Chong, B.H.; Cooper, N.; et al. Standardization of terminology, definitions and outcome criteria in immune thrombocytopenic purpura of adults and children: Report from an international working group. *Blood* 2009, *113*, 2386–2393. [CrossRef] [PubMed]
- Swinkels, M.; Rijkers, M.; Voorberg, J.; Vidarsson, G.; Leebeek, F.W.G.; Jansen, A.J.G. Emerging concepts in immune thrombocytopenia. *Front. Immunol.* 2018, 9, 880. [CrossRef] [PubMed]
- Kayal, L.; Jayachandran, S.; Singh, K. Idiopathic thrombocytopenic purpura. Contemp. Clin. Dent. 2014, 5, 410–414. [CrossRef] [PubMed]
- Lilleyman, J.S. Intracranial haemorrhage in idiopathic thrombocytopenic purpura. Paediatric Haematology Forum of the British Society for Haematology. Arch. Dis. Child. 1994, 71, 251–253. [CrossRef] [PubMed]
- 5. Butros, L.J.; Bussel, J.B. Intracranial hemorrhage in immune thrombocytopenic purpura: A retrospective analysis. *J. Pediatr. Hematol. Oncol.* **2003**, *25*, 660–664. [CrossRef]
- 6. Psaila, B.; Petrovic, A.; Page, L.K.; Menell, J.; Schonholz, M.; Bussel, J.B. Intracranial hemorrhage (ICH) in children with immune thrombocytopenia (ITP): Study of 40 cases. *Blood* 2009, 114, 4777–4783. [CrossRef]
- Bal, M.V.; Koyuncuoglu, C.Z.; Saygun, I. Immune thrombocytopenic purpura presenting as unprovoked gingival hemorrhage: A case report. Open Dent. J. 2014, 8, 164–167. [CrossRef]
- 8. Bussel, J.B. The use of intravenous gamma-globulin in idiopathic thrombocytopenic purpura. *Clin. Immunol. Immunopathol.* **1989**, 53, S147–S155. [CrossRef]
- 9. Fennerty, M.B. Helicobacter pylori. Arch. Intern. Med. 1994, 154, 721-727. [CrossRef]
- 10. Wang, Y.K.; Kuo, F.C.; Liu, C.J.; Wu, M.C.; Shih, H.Y.; Wang, S.S.; Wu, J.Y.; Kuo, C.H.; Huang, Y.K.; Wu, D.C. Diagnosis of *Helicobacter pylori* infection: Current options and developments. *World J. Gastroenterol.* **2015**, *21*, 11221–11235. [CrossRef]

- 11. De Korwin, J.D.; Ianiro, G.; Gibiino, G.; Gasbarrini, A. *Helicobacter pylori* infection and extragastric diseases in 2017. *Helicobacter* 2017, 22 (Suppl. 1), e12411. [CrossRef]
- 12. Goni, E.; Franceschi, F. Helicobacter pylori and extragastric diseases. Helicobacter 2016, 21 (Suppl 1), 45-48. [CrossRef]
- 13. Gasbarrini, A.; Franceschi, F.; Tartaglione, R.; Landolfi, R.; Pola, P.; Gasbarrini, G. Regression of autoimmune thrombocytopenia after eradication of *Helicobacter pylori*. *Lancet* **1998**, *352*, 878. [CrossRef]
- 14. Hwang, J.J.; Lee, D.H.; Yoon, H.; Shin, C.M.; Park, Y.S.; Kim, N. The effects of *Helicobacter pylori* eradication therapy for chronic idiopathic thrombocytopenic purpura. *Gut. Liver* **2016**, *10*, 356–361. [CrossRef] [PubMed]
- 15. Amiri, M. Impact of *Helicobacter pylori* eradication therapy on platelet counts in patients with chronic idiopathic thrombocytopenic purpura. *Glob. J. Health Sci.* 2015, *8*, 35–40. [CrossRef]
- Stasi, R.; Provan, D. Helicobacter pylori and chronic ITP. Hematol. Am. Soc. Hematol. Educ. Program 2008, 2008, 206–211. [CrossRef] [PubMed]
- Krasteva, A.; Panov, V.; Krasteva, A.; Kisselova, A. Oral cavity and systemic diseases—*Helicobacter pylori* and dentistry. *Biotechnol. Biotechnol. Equip.* 2011, 25, 2447–2451. [CrossRef]
- 18. Westblom, T.U.; Bhatt, B.D. Diagnosis of Helicobacter pylori infection. Curr. Top. Microbiol. Immunol. 1999, 241, 215–235. [CrossRef]
- Silva, D.G.; Tinoco, E.M.; Rocha, G.A.; Rocha, A.M.; Guerra, J.B.; Saraiva, I.E.; Queiroz, D.M. *Helicobacter pylori* transiently in the mouth may participate in the transmission of infection. *Mem. Inst. Oswaldo. Cruz.* 2010, 105, 657–660. [CrossRef]
- Ogaya, Y.; Nomura, R.; Watanabe, Y.; Nakano, K. Detection of *Helicobacter pylori* DNA in inflamed dental pulp specimens from Japanese children and adolescents. J. Med. Microbiol. 2015, 64, 117–123. [CrossRef]
- Nomura, R.; Ogaya, Y.; Matayoshi, S.; Morita, Y.; Nakano, K. Molecular and clinical analyses of *Helicobacter pylori* colonization in inflamed dental pulp. *BMC Oral Health* 2018, 18, 64. [CrossRef] [PubMed]
- 22. Mapstone, N.P.; Lynch, D.A.; Lewis, F.A.; Axon, A.T.; Tompkins, D.S.; Dixon, M.F.; Quirke, P. Identification of *Helicobacter pylori* DNA in the mouths and stomachs of patients with gastritis using PCR. *J. Clin. Pathol.* **1993**, *46*, 540–543. [CrossRef] [PubMed]
- 23. Miyabayashi, H.; Furihata, K.; Shimizu, T.; Ueno, I.; Akamatsu, T. Influence of oral *Helicobacter pylori* on the success of eradication therapy against gastric *Helicobacter pylori*. *Helicobacter* **2000**, *5*, 30–37. [CrossRef] [PubMed]
- 24. Wang, J.; Chi, D.S.; Laffan, J.J.; Li, C.; Ferguson, D.A., Jr.; Litchfield, P.; Thomas, E. Comparison of cytotoxin genotypes of *Helicobacter pylori* in stomach and saliva. *Dig. Dis. Sci.* 2002, 47, 1850–1856. [CrossRef]
- Park, C.Y.; Kwak, M.; Gutierrez, O.; Graham, D.Y.; Yamaoka, Y. Comparison of genotyping *Helicobacter pylori* directly from biopsy specimens and genotyping from bacterial cultures. J. Clin. Microbiol. 2003, 41, 3336–3338. [CrossRef]
- Smith, S.I.; Oyedeji, K.S.; Arigbabu, A.O.; Cantet, F.; Megraud, F.; Ojo, O.O.; Uwaifo, A.O.; Otegbayo, J.A.; Ola, S.O.; Coker, A.O. Comparison of three PCR methods for detection of *Helicobacter pylori* DNA and detection of *cagA* gene in gastric biopsy specimens. *World J. Gastroenterol.* 2004, 10, 1958–1960. [CrossRef]
- Nakano, K.; Inaba, H.; Nomura, R.; Nemoto, H.; Takeda, M.; Yoshioka, H.; Matsue, H.; Takahashi, T.; Taniguchi, K.; Amano, A.; et al. Detection of cariogenic *Streptococcus mutans* in extirpated heart valve and atheromatous plaque specimens. *J. Clin. Microbiol.* 2006, 44, 3313–3317. [CrossRef]
- 28. Goodwin, C.S.; Mendall, M.M.; Northfield, T.C. Helicobacter pylori infection. Lancet 1997, 349, 265–269. [CrossRef]
- Hamada, M.; Nomura, R.; Ogaya, Y.; Matayoshi, S.; Kadota, T.; Morita, Y.; Uzawa, N.; Nakano, K. Potential involvement of Helicobacter pylori from oral specimens in overweight body-mass index. Sci. Rep. 2019, 9, 4845. [CrossRef]
- Kadota, T.; Ogaya, Y.; Hatakeyama, R.; Nomura, R.; Nakano, K. Comparison of oral flora before and after triple therapy for Helicobacter pylori eradication in patient with gastric disease. Odontology 2019, 107, 261–267. [CrossRef]
- Iwai, K.; Watanabe, I.; Yamamoto, T.; Kuriyama, N.; Matsui, D.; Nomura, R.; Ogaya, Y.; Oseko, F.; Adachi, K.; Takizawa, S.; et al. Association between *Helicobacter pylori* infection and dental pulp reservoirs in Japanese adults. *BMC Oral. Health* 2019, 19, 267. [CrossRef] [PubMed]
- 32. Mitsuhata, C.; Kado, N.; Hamada, M.; Nomura, R.; Kozai, K. Characterization of the unique oral microbiome of children with Down syndrome. *Sci. Rep.* **2022**, *12*, 14150. [CrossRef] [PubMed]
- Asao, Y.; Iwamoto, Y.; Mitsuhata, C.; Naito, M.; Kozai, K. Three-year survey of oral hygiene conditions of Cambodian public primary school children. J. Oral Sci. 2022, 64, 208–211. [CrossRef] [PubMed]
- 34. Asao, Y.; Iwamoto, Y.; Chea, C.; Chher, T.; Mitsuhata, C.; Naito, M.; Kozai, K. The effect of improving oral health literacy among teachers on the oral health condition of primary schoolchildren in Cambodia. *Eur. J. Paediatr. Dent.* **2022**, *in press*.
- Lauritano, D.; Cura, F.; Candotto, V.; Gaudio, R.M.; Mucchi, D.; Carinci, F. Periodontal pockets as a reservoir of *Helicobacter pylori* causing relapse of gastric ulcer: A review of the literature. J. Biol. Regul. Homeost. Agents 2015, 29, 123–126.
- 36. Tongtawee, T.; Wattanawongdon, W.; Simawaranon, T. Effects of periodontal therapy on eradication and recurrence of *Helicobacter pylori* infection after successful treatment. *J. Int. Med. Res.* **2019**, *47*, 875–883. [CrossRef]
- 37. Kadota, T.; Hamada, M.; Nomura, R.; Ogaya, Y.; Okawa, R.; Uzawa, N.; Nakano, K. Distribution of *Helicobacter pylori* and periodontopathic bacterial species in the oral cavity. *Biomedicines* **2020**, *8*, 161. [CrossRef]
- Payão, S.L.; Rasmussen, L.T. Helicobacter pylori and its reservoirs: A correlation with the gastric infection. World. J. Gastrointest. Pharmacol. Ther. 2016, 7, 126–132. [CrossRef]