

**A** **B**

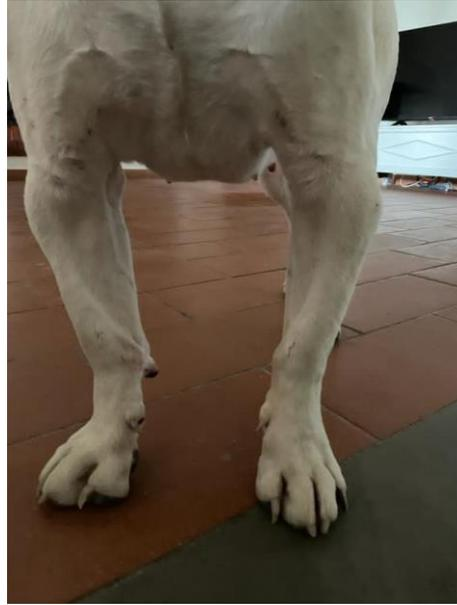

**Figure S1.** Clinical phenotype of the affected female dog (DG0005). **(A)** This dog had short limbs with angular deformities and an outward rotation of the paws. **(B)** Frontal view of the shortened forelimbs.