

Article 'Stealth' Prostate Tumors

Vinayak G. Wagaskar ¹, Osama Zaytoun ^{1,2}, Swati Bhardwaj ³ and Ash Tewari ^{1,*}

- ¹ Department of Urology, Icahn School of Medicine at Mount Sinai Hospital, New York, NY 10029, USA
- ² Urology Department, Alexandria University, Alexandria 21113, Egypt
- ³ Department of Pathology, Icahn School of Medicine at Mount Sinai Hospital, New York, NY 10029, USA
 - * Correspondence: ash.tewari@mountsinai.org; Tel.: +1-212-241-9955

Simple Summary: Efforts are ongoing to improve the diagnosis of prostate cancer. Novel blood and tissue-based biomarkers, advanced imaging modalities and image-guided biopsy techniques have further improved cancer detection rates. However, approximately 30–40% of cancers are still missed. Analysis of radical prostatectomy specimens is the only gold standard method for confirming the presence or absence of cancers. In this article, we aim to study those cancers that are missed by standard biopsy techniques and advanced imaging modalities, the so-called 'Stealth' prostate cancers. We focus on the lobe of the prostate where cancer is not detected on standard biopsy or by preoperative magnetic resonance imaging (MRI). This article helps to explain the significant false negative rates for current diagnostic modalities for prostate cancer. This will help future research to develop new strategies to improve the detection of these 'stealth' tumors.

Abstract: Background: The aim of this study was to determine the false negative rates of prebiopsy magnetic resonance imaging (MRI) and MRI-ultrasound (US) 12-core systematic prostate biopsy (PBx) by analyzing radical prostatectomy specimens. Methods: This retrospective study included 3600 prostate cancer (PCa) patients who underwent robot-assisted laparoscopic radical prostatectomy. Based on comparison of lobe-specific data on final pathology with preoperative biopsy and imaging data, the study population was subdivided into group I—contralateral (CL) benign PBx (n = 983), group II—CL and/or bilateral (BL) non-suspicious mpMRI (n = 2223) and group III—CL benign PBx + non-suspicious mpMRI (n = 688). This population was studied for the presence of PCa, clinically significant PCa (csPCa), extracapsular extension (ECE) (pathological stage pT3), positive frozen section and final positive surgical margin (PSM) in the CL lobe. Descriptive statistics were performed. Results: In subgroups I, II and III, PCa was respectively detected in 21.5%, 37.7% and 19.5% of cases, and csPCa in 11.3%, 16.3% and 10.3% of cases. CL pT3 disease was seen in 4.5%, 4% and 5.5%, and CL surgical margins and/or frozen section analysis were positive in 6%, 7% and 5% of cases in subgroups I, II and III, respectively. Conclusions: There are still significant rates of false negatives in the standard care diagnostics of PCa. Further strategies are required to improve the accuracy of diagnosis and determination of tumor location.

Keywords: prostate cancer; prostate biopsy; magnetic resonance imaging

1. Introduction

The widespread application of prostate-specific antigen (PSA) screening has led to more cases of prostate cancer (PCa) being diagnosed at an earlier clinical stage [1]. In this scenario, transrectal ultrasound-guided prostate biopsy (TRUS PBx) and subsequent pathological analysis are considered the gold standard for cancer diagnosis. Over the past two decades, the PBx scheme has witnessed numerous modifications to improve the biopsy yield [1–3]. Laterally directed extended PBx was found to significantly enhance the diagnosis of PCa compared with conventional sextant biopsy. However, the false negative rate remains substantial [4]. Serefoglou et al. performed repeat 12-core PBx on radical prostatectomy specimens, and surprisingly, the false negative rate of 12-core PBx in this



Citation: Wagaskar, V.G.; Zaytoun, O.; Bhardwaj, S.; Tewari, A. 'Stealth' Prostate Tumors. *Cancers* **2023**, *15*, 3487. https://doi.org/10.3390/ cancers15133487

Academic Editors: Ana Faustino, Paula A. Oliveira and Lúcio Lara Santos

Received: 25 February 2023 Revised: 21 April 2023 Accepted: 3 July 2023 Published: 4 July 2023



Copyright: © 2023 by the authors. Licensee MDPI, Basel, Switzerland. This article is an open access article distributed under the terms and conditions of the Creative Commons Attribution (CC BY) license (https:// creativecommons.org/licenses/by/ 4.0/). series was 32.2% [5]. This relatively high false negative rate may be intuitively attributed to a limited amount of tissue sampled during PBx, the biopsy surgeon's experience, the lack of uniform and standardized biopsy techniques and the random nature of biopsy schemes with a resultant sampling error.

Multiparametric magnetic resonance imaging (mpMRI) has emerged as a promising tool for guiding PBx decision-making. The introduction of mpMRI-targeted PBx has increased the accuracy of clinically significant PCa (csPCa) detection [6–8]. Nevertheless, The American Urological Association raised concern regarding the risk of missing csPCa on negative mpMRI examinations [9]. We recently published our study on a series of 200 men with negative mpMRI, with 18% found to have PCa and 8% csPCa on the subsequent biopsy [9]. That study was performed with the reference standard as PBx. Our prior work on radical prostatectomy patients comparing suspicious vs. non-suspicious MRI demonstrated similar rates of csPCa, positive surgical margins and biochemical recurrence rates in both groups [10].

Here, we aimed to assess the accuracy of PBx and mpMRI in the diagnosis and localization of PCa and csPCa. This was performed by using lobe-specific final pathological data derived from radical prostatectomy specimens as a reference. We believe this will help to better understand the so-called 'stealth' PCa.

2. Materials and Methods

2.1. Study Design

The study was approved by the Institutional Review Board (GCO#14-0175) of the Icahn School of Medicine at Mount Sinai (New York, NY, USA). We retrospectively reviewed the data of 3600 men who underwent robotic-assessed laparoscopic radical prostatectomy (RALP) between 1 January 2014 and 31 December 2022. RALPs were performed by a single surgeon (A.T.) with more than 20 years of experience in the PCa field.

2.1.1. Inclusion and Exclusion Criteria

Patients who underwent RALP were included in the study if they had full preoperative PBx and mpMRI data. Exclusion criteria encompassed PBx schemes of fewer than 12 systemic cores, contraindications or unreadable mpMRI; prior hormonal or radiation manipulation; preoperative PSA > 20 ng/dL; absence of specific documentation on final pathology or missing information for clinical variables (Figure 1).

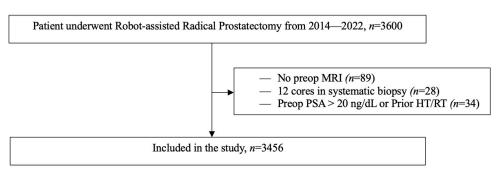

Figure 1. Flow chart depicting inclusion and exclusion criteria used to derive patient population used for data analysis. Abbreviations: MRI: magnetic resonance imaging, PSA: prostate-specific antigen, HT: Hormone therapy, RT: Radiation therapy.

2.1.2. MRI Protocol

Prostate evaluations were conducted using 3T MRI Siemens Skyra systems equipped with a phased-array coil. The following sequences were obtained: multiplanar highresolution T2 fast spin echo (FSE); axial T1 FSE; axial diffusion-weighted imaging; axial T1 in and out of phase; and axial T1 perfusion before and after contrast injection (8 mL of Gadavist (gadobutrol) and 1 mg of glucagon via intramuscular injection). The mpMRI results were evaluated according to Prostate Imaging Reporting and Data System version 2 (PI-RADS v2) [11] by radiologists with more than 5 years of experience in mpMRI prostate imaging (>250 MRI scans per year). Non-suspicious MRI findings were defined as a PI-RADS v2 score of <3.

2.1.3. Biopsy Protocol and Technique

Indications for PBx were one or more of the following: PSA > 4 ng/mL, a 4K score (OPKO Diagnostics, Woburn, MA, USA) of >7%, PSA density of $\geq 0.15 \text{ ng/mL/cm}^3$ or suspicious digital rectal examination (DRE).

A transrectal ultrasound was performed. An amount of 5 cc of 1% Lidocaine was injected into each neurovascular bundle (a total of 10 cc was given). Care was taken to avoid intravascular injection. The prostate was then examined and measured using ellipsoid formula. For patients who had mpMRI suspicion (PI-RADS \geq 3), the Artemis MRI/TRUS fusion device (Innomedicus, Cham, Switzerland) was attached to the ultrasound probe. Range of mobility of the arm was tested to ensure entire prostate from base to apex was reachable for the biopsy. After that, a repeat 360-degree scan was performed of the prostate. Semi-segmentation was performed in both transverse and sagittal views. After this, the MRI was loaded and fused with the ultrasound images.

The target/s on the MRI were identified on ultrasound and the biopsy targets were assigned to that zone. After this, motion artifact and recalibration were corrected under local anesthesia, and four targeted biopsies were taken; path of needle was documented on the Artemis. The targets biopsied were labeled as per location; e.g., Target Right Mid peripheral zone posteromedial. A systemic biopsy was then performed on all 12 quadrants. Systematic biopsies were labeled as Right Lateral Base, Right Medial Base, Right Lateral Mid, Right Medial Mid, Right Lateral Apex, Right Medial Apex, Left Lateral Base, Left Medial Mid, Left Medial Mid, Left Medial Apex.

All biopsies were performed with a spring-loaded biopsy gun and 18-gauge needles with 12 mm average core length. Cores were placed on non-adherent gauze pad and, finally, in a bottle containing 10% formalin [12,13].

2.1.4. Pathological Assessment

An experienced genitourinary pathologist reviewed both PBx samples and RALP specimens (final pathology). Only H&E slides were reviewed for most cases. PIN-4 staining (including AMACR, high molecular weight cytokeratin and CK5/6) was performed on the few suspicious biopsy cases to confirm the diagnosis of cancer when not sufficiently evident based on morphology alone. The final pathology was comprehensively reviewed on a lobe-specific basis per the College of American Pathologists' (CAP) protocol for radical prostatectomy specimens [14]. This included comments on the presence of any PCa, Gleason score, grade group, presence of csPCa, presence of extracapsular extension (ECE) (pathological stage pT3), presence of positive neurosafe/frozen section margins and presence of positive surgical margins (PSM).

2.1.5. Outcome Definitions and Statistical Analysis

Gleason grading system was utilized as proposed by Epstein et al. [13], where Grade Group 1 = Gleason score \leq 6, Grade Group 2 = Gleason score 3 + 4 = 7, Grade Group 3 = Gleason score 4 + 3 = 7, Grade Group 4 = Gleason score 4 + 4 = 8 and Grade Group 5 = Gleason scores 9 and 10. PCa is defined as Gleason Grade Group (GGG) 1 and above, while csPCa is defined as GGG \geq 2 [15]. Based on comparison of lobe-specific data on final pathology with preoperative biopsy and imaging data, study population was further subdivided into three groups (Figure 2):

- I. Contralateral (CL) benign PBx (n = 983).
- II. CL and/or bilateral (BL) non-suspicious mpMRI (n = 2223).
- III. CL benign PBx + non-suspicious mpMRI (n = 688).

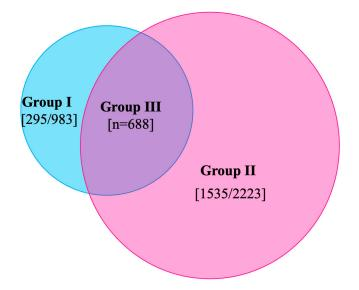

Figure 2. Venn diagram showing distribution of study population in each group. Group III population is an overlap between group I and group II.

This population was studied for presence of any PCa, csPCa, extra-capsular extension (pathological stage pT3), positive frozen section and positive surgical margins in CL lobe (Figure 3).

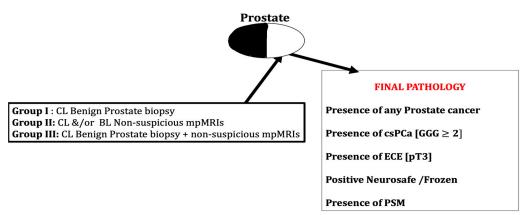

Figure 3. Schematic representation of methodology and study population classification. Patients with contralateral lobe benign prostate biopsy and/or non-suspicious MRI were studied for presence of cancer and other variables in radical prostatectomy specimens. Abbreviations: CL—contralateral, BL—bilateral, mpMRI—multiparametric magnetic resonance imaging, csPCa—clinically significant prostate cancer, ECE—extracapsular extension of cancer, PSM—positive surgical margins.

Descriptive statistics for the three groups were collected. Then, within each group, we compared patients with no CL cancer on final pathology (accurate) versus those with CL cancer (false negative). Results for continuous variables were reported as the median and interquartile range (IQR) and were compared using the Mann–Whitney U test. Results for categorical variables were reported as the frequency and proportion and were compared using a x2 test, as appropriate. All tests were two-tailed with a significance level of p < 0.05.

3. Results

PCa was detected in 21.5%, 37.7% and 19.5% of the three subgroups, respectively. Detection of csPCa was higher in group II (16.3%) than in the other two groups (11.3% and 10.3%, respectively). Other pathological findings were comparable between the study groups (Table 1).

_

Final Pathology Parameters	Group I: <i>n</i> = 983 (%)	Group II: <i>n</i> = 2223 (%)	Group III: <i>n</i> = 688 (%)
Presence of any PCa, no (%)	212 (21.5)	825 (37.7)	134 (19.5)
Presence of csPCa, no (%)	111 (11.3)	362 (16.3)	71 (10.3)
Presence of ECE (pT3), no (%)	45 (4.5)	85 (3.8)	38 (5.5)
Positive frozen section analysis, no (%)	51 (5.2)	102 (4.5)	27 (4)
Presence of PSMs, no (%)	18 (1.8)	61 (2.7)	11 (1.5)

Table 1. Comparative analysis between the three subgroups regarding the final pathological findings.

Abbreviations: PCa—prostate cancer, csPCa—clinically significant prostate cancer, ECE—extracapsular extension of cancer, PSM—positive surgical margins.

Table 2 depicts clinical characteristics for group I. Per final pathology, accurate concordance with biopsy results was shown in 78.5% (no CL cancer detected), while CL PCa was diagnosed in the rest, giving a false negative value of 21.5%. Both patient cohorts showed comparable age and median PSA at the time of diagnosis. Of note, the cohort with CL cancer on final pathology had statistically significant higher African American (AA) race, biopsy GGG, pathological T3 stage and PSM.

Table 2. Comparison between cohorts with accurate versus false negative results in group I.

Variable	Patients with No CL Cancer on Final Pathology: Accurate, n = 771 (78.5%)	Patient with CL Cancer on Final Pathology: False Negative, n = 212 (21.5%)	p Value
Median age in years	64	63	0.429
Race			
AA	80 (10.4)	37 (17.5)	-0 0 00 *
White	437 (56.7)	119 (56.1)	<0.023 *
Others	254 (32.9)	56 (26.4)	
BMI	26.9	27.1	0.362
Family history of PCa			
No	582 (75.5)	164 (77.4)	0.320
Yes	189 (24.5)	48 (22.6)	
Median PSA at diagnosis	6.1	6.3	0.258
Median prostate volume (cc)	40	39	0.381
Biopsy GGG			
1	101 (13.1)	21 (9.9)	
2	295 (38.3)	93 (43.9)	0.010.4
3	201 (26.1)	51 (24.1)	0.019 *
4	122 (15.8)	22 (10.4)	
5	52 (6.7)	25 (11.8)	
MRI PI-RADS lesions			
1–2	105 (13.6)	23 (10.8)	
3	81 (10.5)	13 (6.1)	0.129
4	368 (47.7)	107 (50.5)	
5	217 (28.1)	69 (32.5)	
Final pathology GGG			
1	71 (9.2)	16 (7.5)	
2	412 (53.4)	103 (48.6)	0.056
3	202 (26.2)	63 (29.7)	
4	38 (4.9)	10 (4.7)	
5	48 (6.2)	20 (9.4)	

Variable	Patients with No CL Cancer on Final Pathology: Accurate, n = 771 (78.5%)	Patient with CL Cancer on Final Pathology: False Negative, n = 212 (21.5%)	p Value
Pathology T stage			
T2	660 (85.6)	133 (62.7)	< 0.001 *
T3	111 (14.4)	79 (37.3)	
PSMs			
Absent	736 (95.5)	187 (88.2)	< 0.001 *
Present	35 (4.5)	25 (11.8)	

Table 2. Cont.

Abbreviations: CL-contralateral, AA-African American race, PCa-prostate cancer, PSA-prostate specific antigen, GGG—Gleason Grade Group, MRI—magnetic resonance imaging, PI-RADS—Prostate Imaging Radiology And Data System, PSM—positive surgical margins. * *p* value < 0.05.

Regarding group II, accurate and false negative results were encountered in 62.3% and 37.7%, respectively. Patients with CL cancer on final pathology had non-suspicious MRI PI-RADS lesions in 40.2% compared to 1% in patients with no CL cancer cohort (*p* value < 0.001) (Table 3).

Variable	Patients with No CL Cancer on Final Pathology: Accurate n = 1398 (62.3%)	Patient with CL Cancer on Final Pathology: False Negative n = 825 (37.7%)	p Value
Median age in years	64	63	0.429
Race			
AA	158 (11.3)	131 (15.9)	0.001 *
White	855 (61.2)	497 (60.2)	<0.001 *
Others	385 (22.4)	197 (23.9)	
BMI	26.9	27.1	0.362
Family history of PCa			
No	1072 (76.7)	656 (79.5)	0.067
Yes	326 (23.3)	169 (20.5)	
Median PSA at diagnosis	6.0	6.0	0.258
Median prostate volume (cc)	39	39	0.381
Biopsy GGG			
1	225 (16.1)	175 (21.2)	
2	553 (39.6)	323 (39.2)	0.032 *
3	305 (21.8)	165 (20.0)	
4	196 (14.0)	98 (11.9)	
5	119 (8.5)	64 (7.8)	
MRI PI-RADS lesions			
1–2	13(1)	332 (40.2)	<0.001 *
3	162 (11.6)	62 (7.5)	
4	716 (51.2)	252 (30.5)	
5	507 (36.3)	179 (21.7)	

Variable	Patients with No CL Cancer on Final Pathology: Accurate n = 1398 (62.3%)	Patient with CL Cancer on Final Pathology: False Negative n = 825 (37.7%)	p Value
Final pathology GGG			
1	127 (9.1)	98 (11.9)	
2	764 (54.6)	480 (58.2)	0.017 *
3	344 (24.6)	174 (21.1)	0.017 *
4	60 (4.3)	24 (2.9)	
5	103 (7.4)	49 (5.9)	
Pathology T stage			
T2	1154 (82.5)	570 (69.1)	<0.001 *
T3	244 (17.5)	255 (30.9)	
PSMs			
Absent	1336 (95.6)	738 (89.5)	<0.001 *
Present	62 (4.4)	87 (10.5)	

Table 3. Cont.

Abbreviations: CL—contralateral, AA—African American race, PCa—prostate cancer, PSA—prostate-specific antigen, GGG—Gleason Grade Group, MRI—magnetic resonance imaging, PI-RADS—Prostate Imaging Radiology And Data System, PSM—positive surgical margins. * *p* value < 0.05.

False-negative results were encountered in 19.5% of patients in group III. This cohort showed statistically significant pathological T3 stage and PSMs in terms of cohort accurate correlation (Table 4). Figure 4 shows an example of GGG4 cancer that was missed on biopsy and prebiopsy MRI.

Variable	Patients with No CL Cancer on Final Pathology: Accurate, n = 554 (81.5%)	Patient with CL Cancer on Final Pathology: False Negative, n = 134 (19.5%)	p Value
Median age in years	64	63	0.429
Race			
AA	53 (9.6)	19 (14.2)	0.002
White	314 (56.7)	82 (61.2)	0.093
Others	187 (33.8)	33 (24.6)	
BMI	26.9	27.1	0.362
Family history of PCa			
No	416 (75.1)	103 (76.9)	0.320
Yes	138 (24.9)	31 (23.1)	
Median PSA at diagnosis	6.1	6.3	0.258
Median prostate volume (cc)	40	39	0.381
Biopsy GGG			
1	66 (11.9)	4 (3)	
2	210 (37.9)	57 (42.5)	0.001 ×
3	142 (25.6)	44 (32.8)	0.001 *
4	92 (16.6)	13 (9.7)	
5	44 (7.9)	16 (11.9)	

Table 4. Comparison between cohorts with accurate versus false negative results in group III.

Variable	Patients with No CL Cancer on Final Pathology: Accurate, n = 554 (81.5%)	Patient with CL Cancer on Final Pathology: False Negative, n = 134 (19.5%)	p Value
MRI PI-RADS lesions			
1–2	5 (1)	2 (1)	
3	57 (10.3)	8 (6)	0.129
4	317 (57.2)	72 (53.7)	
5	175 (31.6)	52 (38.8)	
Final pathology GGG			
1	71 (9.2)	16 (7.5)	
2	412 (53.4)	103 (48.6)	0.05(
3	202 (26.2)	63 (29.7)	0.056
4	38 (4.9)	10 (4.7)	
5	48 (6.2)	20 (9.4)	
Pathology T stage			
T2	465 (83.9)	81(60.4)	<0.001 *
T3	89 (16.1)	53 (39.6)	
PSMs			
Absent	532 (96)	118 (88.1)	<0.001 *
Present	22 (4)	16 (11.9)	

Table 4. Cont.

Abbreviations: CL—contralateral, AA—African American race, PCa—prostate cancer, PSA—prostate specific antigen, GGG—Gleason Grade Group, MRI—magnetic resonance imaging, PI-RADS—Prostate Imaging Radiology And Data System, PSM—positive surgical margins. * *p* value < 0.05.

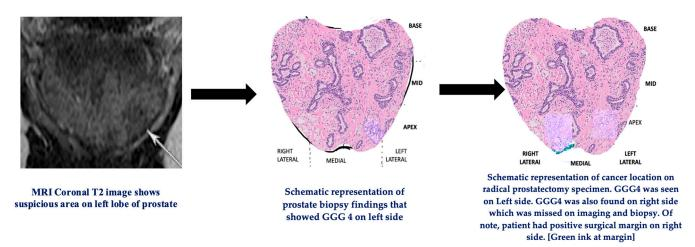

Figure 4. Prebiopsy MRI followed by schematic representation of GGG4 cancer prostate biopsy and radical prostatectomy. Patient had cancer on right side that was missed on prebiopsy MRI and prostate biopsy. Abbreviations: MRI—magnetic resonance imaging, GGG—Gleason Grade Group.

4. Discussion

Diagnosis of PCa has primarily relied on laboratory tests and MRI followed by MRIguided PBx. Efforts are ongoing to improve cancer diagnosis by involving biomarkers (4K score, select MDx, etc.) or using nomogram-derived calculators [16–18].

Military 'stealth' aircraft are designed with fascinating technology that makes their sonar or radar detection challenging. These aircraft are of similar size to other military aircraft but are made of special absorbent materials with unique shapes and contours that cannot be detected by radar [19]. In the current study, we introduce the term 'stealth PCa' to describe tumors that are missed on initial evaluation (systematic biopsy, mpMRI) and subsequently diagnosed via a prostatectomy specimen. We utilized lobe-specific final

pathology of RALP specimens to assess the actual yield of current standard diagnostics for PCa.

Although the false negative rate of random biopsy protocols is well documented in the literature, we expect that the introduction of MRI and subsequent target biopsy will improve cancer detection and localization. However, counterintuitively, false negative results and, hence, 'stealth' tumors were still encountered. We still believe that we are far from precise tumor localization even with extensive expertise in the field of PCa similar to that of our surgeon.

Our study confers three key features: First, a significant number of csPCa cases are missed by mpMRI. It was shown that mpMRI improves the detection of csPCa as well as contributes to reducing the number of unnecessary PBx. Nevertheless, false negative rates of csPCa for non-suspicious MRI range from 2% to 18% [9,20]. We observed a 16% false negative rate in the diagnosis of csPCa in men with non-suspicious MRI, which is in concordance with published studies.

Second, non-suspicious mpMRI and systematic biopsy miss 11–16% of clinically significant 'stealth' PCa. The authors believe this is the most critical conclusion of our analysis and should be regarded with extreme caution. We still confirm that mpMRI and subsequent target biopsy have revolutionized the scope of PCa diagnosis. mpMRI provides anatomical and functional details as well as excellent positive predictive and negative predictive values.

In 2017, the PROMIS trial demonstrated that using mpMRI as an initial triage for men with an elevated PSA could allow 27% of patients to avoid a primary biopsy and diagnose 5% fewer clinically insignificant cancers. When compared to using a standard TRUS-guided PBx pathway, using mpMRI to guide biopsy can allow urologists to detect 18% more cases of significant cancers [21]. Hence, an MRI-guided biopsy followed by a systematic biopsy has been the gold standard in PCa diagnosis. Therefore, it is still an integral part of our own current practice that involves routine prebiopsy mpMRI. We believe that larger prospective studies are still needed to validate this critical conclusion.

Sampling error on needle PBx has been well demonstrated in the literature. It is due to a small amount of tissue (approximately 0.04% of the average gland volume) that is removed by thin-core needle biopsies [22]. Therefore, false negative rates are commonly encountered. Some authors confirmed a statement similar to our second conclusion. Kim et al. studied 730 radical prostatectomy specimens and compared them to combined systemic TRUS PBx of at least 12 cores and mpMRI. They concluded that this combination did not provide reliable accuracy in predicting the true unilaterality of PCa [23]. In another study by the same group, the sensitivity, specificity, positive predictive value and negative predictive value of mpMRI to predict csPCa were 74.3%, 45.5%, 95.5% and 10.2%, respectively [24].

We hypothesize that these challenges in accurate preoperative PCa localization may be attributed to the high heterogeneity and multifocality behavior of the disease itself. Additionally, this confirms that even with these marvelous advances in PCa diagnostics, we still lack the best tools for precise cancer detection and localization. We have initiated a trial on the wide application of micro-ultrasound to better localize PCa preoperatively; however, details of such trials are beyond the scope of this study.

Third, the presence of AA race and biopsy $GGG \ge 2$ increases the possibilities of CL 'stealth' tumors. Molecular and genomic differences in the tumor biology of AA men have been widely studied to explain the aggressiveness and increased incidences of PCa compared with the non-Hispanic white population. Our prior work on AA men showed increased biopsy GGG upgrading and increased incidences of biochemical recurrence compared with other men. Herein, we found that AA men have increased incidences of 'stealth' tumors. The Gleason grading system is still a commanding predictor of PCa; the higher the grade, the worse the outcome. In our series, patients with $GGG \ge 2$ have an increased incidence of CL stealth tumors. Surprisingly, our study also highlighted that there is no significance due to age, median PSA, family history of PCa or median prostate

volume in determining the presence of CL 'stealth' tumors; i.e., we found no correlation of age, median PSA or prostate volume in men with vs. without CL 'stealth' tumors.

This study has its limitations. Firstly, it was retrospective in nature, where all the data were derived from our database. Second, the preoperative MRI/TRUS-guided 12-core PBxs were not performed by the same physician. Although there is no evidence to support any differences in the results of PBx between the performing urologists, we believe this factor may have influenced our data. Lastly, this study included only men with previously positive PBx that were recommended for and then underwent RALP and, therefore, excluded men with false negative initial biopsy, clinically insignificant prostate cancers not requiring RALP and others that underwent different treatment options (radiation, focal therapy, hormonal therapy, etc.). Therefore, the actual risk of a false negative biopsy may be much higher, and further studies are required to address this confounding factor.

5. Conclusions

The current standards of care for diagnostics for PCa (PSA, DRE, MRI and MRI–USguided prostate biopsy or 12-core systematic biopsy) have significant false negative rates. Further strategies are required to improve the accuracy of diagnosis.

Author Contributions: Conceptualization, A.T. and V.G.W.; methodology, V.G.W., O.Z., S.B. and A.T.; software, V.G.W.; validation, V.G.W., O.Z., S.B. and A.T.; formal analysis, V.G.W., O.Z., S.B. and A.T.; investigation, V.G.W., O.Z., S.B. and A.T.; resources, V.G.W.; data curation, V.G.W.; writing—original draft preparation, V.G.W. and O.Z.; writing—review and editing, V.G.W., O.Z., S.B. and A.T.; visualization, V.G.W.; supervision, A.T.; project administration, A.T. All authors have read and agreed to the published version of the manuscript.

Funding: This research received no external funding.

Institutional Review Board Statement: This retrospective study was approved by the Institutional Review Board (GCO#14-0175) of the Icahn School of Medicine at Mount Sinai within the Mount Sinai Health System in New York City.

Informed Consent Statement: Informed consent was obtained from all subjects involved in the study.

Data Availability Statement: The data presented in this study are available on request from the corresponding author. The data are not publicly available due to ethical restrictions.

Conflicts of Interest: Dr. Ash Tewari has served as a site PI on pharma-/industry-sponsored clinical trials from Kite Pharma, Lumicell Inc., Dendreon and Oncovir Inc. His institution has received research funding (grants) from DOD, NIH, Axogen, Intuitive Surgical, AMBFF and other philanthropical organizations. Dr. A.K. Tewari has served as an unpaid consultant for Roivant Biosciences and advisor to Promaxo. He owns equity in Promaxo. The rest of the authors do not have conflict of interest.

References

- Zaytoun, O.M.; Jones, J.S. Prostate cancer detection after a negative prostate biopsy: Lessons learnt in the Cleveland Clinic experience. *Int. J. Urol.* 2011, 18, 557–568. [CrossRef] [PubMed]
- Heidenreich, A.; Aus, G.; Bolla, M.; Joniau, S.; Matveev, V.B.; Schmid, H.P.; Zattoni, F. EAU guidelines on prostate cancer. *Eur. Urol.* 2008, 53, 68–80. [CrossRef] [PubMed]
- Scattoni, V.; Zlotta, A.; Montironi, R.; Schulman, C.; Rigatti, P.; Montorsi, F. Extended and saturation prostatic biopsy in the diagnosis and characterisation of prostate cancer: A critical analysis of the literature. *Eur. Urol.* 2007, *52*, 1309–1322. [CrossRef]
- Roehl, K.A.; Antenor, J.A.; Catalona, W.J. Serial biopsy results in prostate cancer screening study. J. Urol. 2002, 167, 2435–2439. [CrossRef] [PubMed]
- 5. Serefoglu, E.C.; Altinova, S.; Ugras, N.S.; Akincioglu, E.; Asil, E.; Balbay, M.D. How reliable is 12-core prostate biopsy procedure in the detection of prostate cancer? *Can Urol. Assoc. J.* **2013**, *7*, E293–E298. [CrossRef]
- Sonn, G.A.; Chang, E.; Natarajan, S.; Margolis, D.J.; Macairan, M.; Lieu, P.; Huang, J.; Dorey, F.J.; Reiter, R.E.; Marks, L.S. Value of targeted prostate biopsy using magnetic resonance-ultrasound fusion in men with prior negative biopsy and elevated prostate-specific antigen. *Eur. Urol.* 2014, 65, 809–815. [CrossRef]
- Valerio, M.; Donaldson, I.; Emberton, M.; Ehdaie, B.; Hadaschik, B.A.; Marks, L.S.; Mozer, P.; Rastinehad, A.R.; Ahmed, H.U. Detection of Clinically Significant Prostate Cancer Using Magnetic Resonance Imaging-Ultrasound Fusion Targeted Biopsy: A Systematic Review. *Eur. Urol.* 2015, *68*, 8–19. [CrossRef]

- Tonttila, P.P.; Lantto, J.; Pääkkö, E.; Piippo, U.; Kauppila, S.; Lammentausta, E.; Ohtonen, P.; Vaarala, M.H. Prebiopsy Multiparametric Magnetic Resonance Imaging for Prostate Cancer Diagnosis in Biopsy-naive Men with Suspected Prostate Cancer Based on Elevated Prostate-specific Antigen Values: Results from a Randomized Prospective Blinded Controlled Trial. *Eur. Urol.* 2016, 69, 419–425. [CrossRef]
- Wagaskar, V.G.; Levy, M.; Ratnani, P.; Moody, K.; Garcia, M.; Pedraza, A.M.; Parekh, S.; Pandav, K.; Shukla, B.; Prasad, S.; et al. Clinical Utility of Negative Multiparametric Magnetic Resonance Imaging in the Diagnosis of Prostate Cancer and Clinically Significant Prostate Cancer. *Eur. Urol. Open Sci.* 2021, 28, 9–16. [CrossRef]
- Wagaskar, V.G.; Ratnani, P.; Levy, M.; Moody, K.; Garcia, M.; Pedraza, A.M.; Parekh, S.; Pandav, K.; Shukla, B.; Sobotka, S.; et al. Clinical characteristics and oncological outcomes in negative multiparametric MRI patients undergoing robot-assisted radical prostatectomy. *Prostate* 2021, *81*, 772–777. [CrossRef]
- Weinreb, J.C.; Barentsz, J.O.; Choyke, P.L.; Cornud, F.; Haider, M.A.; Macura, K.J.; Margolis, D.; Schnall, M.D.; Shtern, F.; Tempany, C.M.; et al. PI-RADS Prostate Imaging-Reporting and Data System: 2015, Version 2. *Eur. Urol.* 2016, *69*, 16–40. [CrossRef] [PubMed]
- Kanao, K.; Kajikawa, K.; Kobayashi, I.; Muramatsu, H.; Morinaga, S.; Nishikawa, G.; Kato, Y.; Watanabe, M.; Nakamura, K.; Sumitomo, M. Utility of a novel biopsy instrument with long side-notch needle in the selection of patients for active surveillance. *J. Clin. Oncol.* 2017, 35 (Suppl. 15), e16581. [CrossRef]
- Wagaskar, V.G.; Zaytoun, O.; Kale, P.; Pedraza, A.; Haines, K., 3rd; Tewari, A. Robot-assisted simple prostatectomy for prostates greater than 100 g. World J. Urol. 2023, 41, 1169–1174. [CrossRef] [PubMed]
- Protocol for the Examination of Radical Prostatectomy Specimens from Patients with Carcinoma of the Prostate Gland. Available online: https://documents.cap.org/protocols/Prostate_4.2.0.0.REL_CAPCP.pdf (accessed on 8 February 2023).
- Epstein, J.I.; Zelefsky, M.J.; Sjoberg, D.D.; Nelson, J.B.; Egevad, L.; Magi-Galluzzi, C.; Vickers, A.J.; Parwani, A.V.; Reuter, V.E.; Fine, S.W.; et al. A Contemporary Prostate Cancer Grading System: A Validated Alternative to the Gleason Score. *Eur. Urol.* 2016, 69, 428–435. [CrossRef]
- Wagaskar, V.G.; Sobotka, S.; Ratnani, P.; Young, J.; Lantz, A.; Parekh, S.; Falagario, U.G.; Li, L.; Lewis, S.; Haines, K., 3rd; et al. A 4K score/MRI-based nomogram for predicting prostate cancer, clinically significant prostate cancer, and unfavorable prostate cancer. *Cancer Rep.* 2021, 4, e1357. [CrossRef]
- Wagaskar, V.G.; Levy, M.; Ratnani, P.; Sullimada, S.; Gerenia, M.; Schlussel, K.; Choudhury, S.; Gabriele, M.; Haas, I.; Haines, K., 3rd; et al. A SelectMDx/magnetic resonance imaging-based nomogram to diagnose prostate cancer. *Cancer Rep.* 2023, 6, e1668. [CrossRef]
- Wagaskar, V.G.; Lantz, A.; Sobotka, S.; Ratnani, P.; Parekh, S.; Falagario, U.G.; Li, L.; Lewis, S.; Haines Iii, K.; Punnen, S.; et al. Development and External Validation of a Prediction Model to Identify Candidates for Prostate Biopsy. Urol. J. 2022, 19, 379–385. [PubMed]
- 19. Parker, M. Chapter 18-Radar Basics. In *Digital Signal Processing 101*, 2nd ed.; Parker, M., Ed.; Newnes: London, UK, 2017; pp. 231–240.
- Oishi, M.; Shin, T.; Ohe, C.; Nassiri, N.; Palmer, S.L.; Aron, M.; Ashrafi, A.N.; Cacciamani, G.E.; Chen, F.; Duddalwar, V.; et al. Which Patients with Negative Magnetic Resonance Imaging Can Safely Avoid Biopsy for Prostate Cancer? *J. Urol.* 2019, 201, 268–276. [CrossRef]
- Ahmed, H.U.; El-Shater Bosaily, A.; Brown, L.C.; Gabe, R.; Kaplan, R.; Parmar, M.K.; Collaco-Moraes, Y.; Ward, K.; Hindley, R.G.; Freeman, A.; et al. Diagnostic accuracy of multi-parametric MRI and TRUS biopsy in prostate cancer (PROMIS): A paired validating confirmatory study. *Lancet* 2017, 389, 815–822. [CrossRef]
- 22. Cheng, L.; Mazzucchelli, R.; Jones, T.D.; Lopez-Beltran, A.; Montironi, R. Chapter 3—The Pathology of Prostate Cancer. In *Early Diagnosis and Treatment of Cancer Series: Prostate Cancer*; Su, L.-M., Ed.; W.B. Saunders: Philadelphia, PA, USA, 2010; pp. 45–83.
- Kim, J.J.; Kim, T.; Lee, H.; Byun, S.S.; Lee, S.E.; Choe, G.; Hong, S.K. Prediction of unilateral prostate cancer by the combination of transrectal ultrasonography-guided prostate biopsy and multi-parametric magnetic resonance imaging: A real-life experience. *PLoS ONE* 2018, 13, e0202872.
- Kim, J.J.; Byun, S.-S.; Lee, S.E.; Lee, H.J.; Choe, G.; Hong, S.K. A negative multiparametric magnetic resonance imaging finding does not guarantee the absence of significant cancer among biopsy-proven prostate cancer patients: A real-life clinical experience. *Int. Urol. Nephrol.* 2018, 50, 1989–1997. [CrossRef] [PubMed]

Disclaimer/Publisher's Note: The statements, opinions and data contained in all publications are solely those of the individual author(s) and contributor(s) and not of MDPI and/or the editor(s). MDPI and/or the editor(s) disclaim responsibility for any injury to people or property resulting from any ideas, methods, instructions or products referred to in the content.