



Case Report

# Pleomorphic Adenoma of External Auditory Canal: Case Report of First Endoscopic Resection and Literature Review

Sven Beckmann <sup>1</sup>, Matthias S. Dettmer <sup>2</sup>, Marco D. Caversaccio <sup>1</sup>, Roland Giger <sup>1,\*,†</sup> and Lukas Anschuetz <sup>1</sup>

- Department of Otorhinolaryngology, Head and Neck Surgery, Inselspital, Bern University Hospital, University of Bern, 3010 Bern, Switzerland; sven.beckmann@insel.ch (S.B.); marco.caversaccio@insel.ch (M.D.C.); lukas.anschuetz@insel.ch (L.A.)
- <sup>2</sup> Institute of Pathology, University of Bern, 3010 Bern, Switzerland; matthias.dettmer@pathology.unibe.ch
- \* Correspondence: roland.giger@insel.ch; Tel.: +41-31-632-29-31; Fax: +41-31-632-88-09
- † Equal last shared authorship.

Received: 7 April 2020; Accepted: 15 May 2020; Published: 20 May 2020



Abstract: Ceruminous pleomorphic adenoma is a very rare, mostly benign tumor originating from the ceruminal glands in the external auditory canal. Histologically, it is a mixed tumor with epithelial and stromal parts of different proportions, and is recognized today by the World Health Organization (WHO) as a ceruminous adenoma. Similar to the pleomorphic adenoma of salivary glands, recurrence or malignant degeneration with cellular atypia and metastasis can occur on rare occasions. Here, we describe an 87-year old female patient with a growing spherical mass in the right external auditory canal. After exclusive endoscopic tumor resection, a ceruminous pleomorphic adenoma was histologically diagnosed. Due to the absence of nuclear pleomorphism, no increased mitotic rate, no perineural invasion and no fusion transcripts of the MYB or MYBL1 gene loci, an adenoid cystic carcinoma could be excluded. The postoperative course was without any evidence of complications. A literature review identified 44 articles with 49 patients that were considered. Hearing loss and ear sensations were the most commonly reported symptoms. Most cases underwent an excision via an endaural or retroauricular approach. Recurrences were described in four patients, three of which had a malignant transformation.

**Keywords:** Pleomorphic adenoma; external auditory canal; ceruminal gland tumor; ceruminous adenoma; endoscopic ear surgery

## 1. Introduction

Pleomorphic adenoma is one of the most common tumors in the head and neck area. It usually occurs in the large salivary glands, although numerous other localizations have been described [1]. With an incidence of 4.3/100,000 persons per year, pleomorphic adenoma in the parotid gland is the most common salivary gland tumor; it should be resected because of its growth tendency and possible malignant transformation [2]. Therapeutically, a superficial or total parotidectomy is typically performed in most cases, although recently, partial superficial parotidectomy and extracapsular dissection as limited surgery are a suitable alternative in selected patients [3]. There is even the possibility of an endoscopically assisted extracapsular dissection with cosmetically favorable outcomes, although the long-term outcomes of this procedure are not well known [4].

A much more rarely affected area for pleomorphic adenomas is the external auditory canal (EAC), as first described in 1951 [5]. Since then, only a few cases have been reported in the literature.

Medicina **2020**, 56, 248 2 of 11

The manifestation of pleomorphic adenomas in the EAC is not completely understood, although the ceruminal glands may be the origin of the tumors.

With the spread of endoscopic surgery for middle ear pathologies, this technique has also been used successfully for diseases in the EAC [6]. To our knowledge, this is the first reported case of exclusive endoscopic resection of a pleomorphic adenoma of the EAC.

## 2. Presentation of Case Report

An 87-year-old female patient underwent a superficial biopsy of a  $1.2 \times 0.4$  cm spherical mass in the right EAC at the transition from the cartilaginous to the bony part in an external setting. The mass grew in the five subsequent months and was treated again in an external setting with a second, more extensive biopsy of the  $1.3 \times 1.0 \times 0.6$  cm actual-size lesion.

The initial biopsy revealed a ceruminous adenoma, whereby a ceruminous pleomorphic adenoma or ceruminous adenocarcinoma could not be excluded due to the superficial nature of the biopsy. The second biopsy of the growing mass identified a basaloid biphasic neoplasia with chondromyxoid stroma. In addition to a ceruminous pleomorphic adenoma, a ceruminous adenoid cystic carcinoma was another differential diagnosis in the second biopsy.

The patient was then allocated to our ENT-Department. Apart from having a known sensorineural hearing loss on both sides, she was asymptomatic. Otalgia, otorrhea, facial paralysis or taste disorders were absent. Otoendoscopy revealed a mass at the posterior wall of the EAC with otherwise normal ear findings (Figure 1). Computed tomography imaging (CT) showed a soft tissue-like exophytic mass without bony erosion of the EAC (Figure 2).

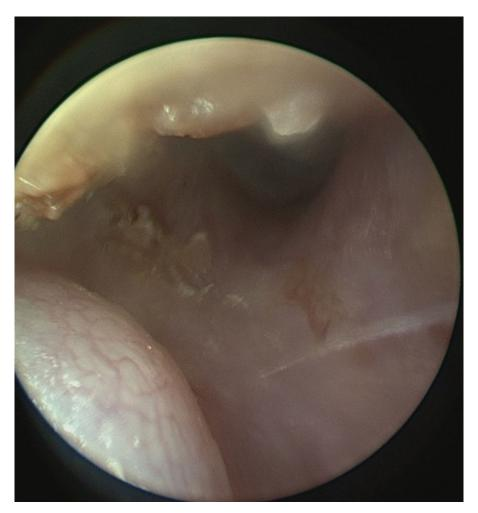

Figure 1. Endoscopic view on the tumor at the right posterior external auditory canal.

Medicina 2020, 56, 248 3 of 11

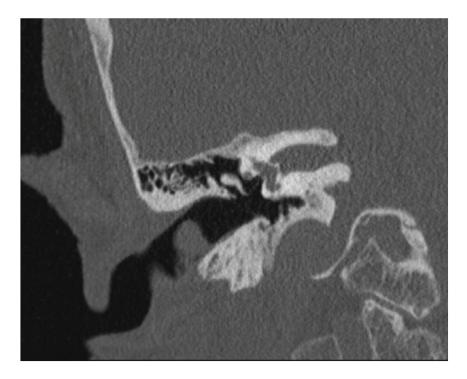

**Figure 2.** Computed tomography imaging (coronal plane) shows a homogeneous tumor in the right external auditory canal without evidence of bone erosion.

Therefore, it was decided that an exclusive endoscopic tumor resection should be performed up to the cartilaginous and bony part of the EAC, including perichondrium and periosteum, while covering the defect using a biomembrane (Bio Design, COOK Medical®). The tumor was resected according to its macroscopic aspect, and subsequently, resections in all directions were performed during the same operation. This comprised a complete resection.

Finally, the existence of a ceruminous pleomorphic adenoma was assumed due to a lack of nuclear pleomorphism, no increased mitotic rate, no perineural invasion and no fusion transcripts of the *MYB* or *MYBL1* gene loci for an adenoid cystic carcinoma (Figure 3).

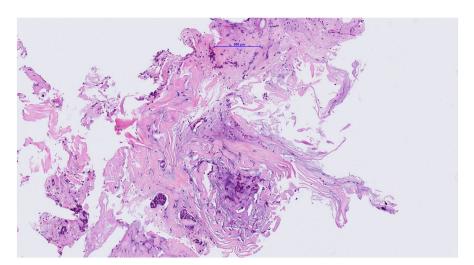

**Figure 3.** Admixture of ductules/tubules and matrix stroma including myxoid and hyaline foci. Some spindle shaped cells in loose connective tissue and fibrous backgrounds. No evidence of malignant growth pattern, no perineuralor vascular invasion. No nuclear pleomorphism or increased mitotic rate.

Medicina 2020, 56, 248 4 of 11

The postoperative course showed a completely re-epithelialized EAC at 6 weeks and without any evidence of complications or regrowth up to 4.5 months after the operation.

### 3. Discussion

The rarity of this pathology in this localization led us to conduct a literature review on current diagnostic and therapeutic management. Included were case reports of pathologically confirmed pleomorphic adenoma in the area of the EAC in English from any time period. Case reports published in other languages were excluded, as were localizations other than the EAC, as well as tumor invasion to the EAC from the parotid gland.

The search and review process is illustrated in Figure 4. A total of 44 articles describing 49 patients with pleomorphic adenoma of the EAC were included. Summaries of the included patients are presented in Table 1.

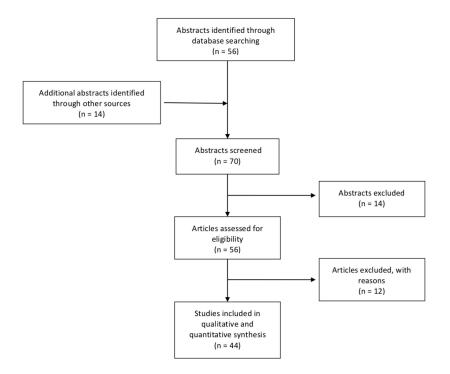

Figure 4. Flow diagram of case report selection.

Pleomorphic adenoma in the EAC usually occur in the posterior part (34.7%, n = 17), seem to be unrelated to gender and are usually symptomatic, e.g., through hearing loss or ear sensations (40.8% each, n = 20). The entity requires adequate surgical therapy with sufficient safety margins as well as regular and long-term follow-up due to the potential risk of recurrence in 8.2% (n = 4) and malignancy in 6.1% (n = 3) of cases. So far, only endaural and retroauricular approaches and one transcanal approach have been described in the literature; our case reports the first endoscopic approach, as described above. We chose endoscopic resection due to the minimal invasiveness of the procedure with short postoperative pain and healing times for the comparable cholesteatoma of the EAC [6]. Compared to the microscopic approach, the endoscopic approach makes it possible to obtain a continuous overview of the surgical area in the EAC through one-handed endoscopic handling, although this requires a one-handed surgical technique. Notably, bleeding control as a one-handed technique requires practice, but can safely be achieved by topical and injected epinephrine [49].

**Table 1.** Patient's characteristics, type of surgery and outcome.

| Author                       | Number/Age/Gender | EAC                  | Symptoms        | Size                                | Therapy          | Relapse          |
|------------------------------|-------------------|----------------------|-----------------|-------------------------------------|------------------|------------------|
| Mark et al., 1951 [5]        | 1/37/f            | anterior             | LM*             | $25 \times 13 \times 17 \text{ mm}$ | Exc              | No rec           |
| Fink, 1953 [7]               | 1/57/m            | N/A                  | OR              | 5 mm Diameter                       | Exc              | No rec           |
| Nandi et al., 1961 [8]       | 1/79/f            | posterior            | OL/OR/H/HL/FP/D | 17 × 13 mm                          | Mast/En-Exc      | No rec           |
| Smith et al., 1962 [9]       | 1/60/f            | superior             | LM*/OL          | $35 \times 10 \text{ mm}$           | Exc/Rad          | No rec           |
| Tung et al., 1963 [10]       | 1/33/m            | N/A                  | LM*/OR          | $15 \times 8 \times 9 \text{ mm}$   | Exc              | No rec           |
| Cankar et al., 1964 [11]     | 1/27/f            | N/A                  | N/A             | N/A                                 | Exc              | No FU            |
| Batsakis et al., 1967 [12]   | 1/71/f            | posterior            | N/A             | $20 \times 20 \times 15 \text{ mm}$ | Exc/Rad          | Rec              |
| Nail et al., 1967 [13]       | 1/70/f            | posterior            | OL/OR/TI        | N/A                                 | Exc              | No rec           |
| Pahor et al., 1975 [14]      | 1/53/m            | superior             | HL/TI           | $25 \times 20 \times 15 \text{ mm}$ | En-Exc           | No rec           |
| Baker et al., 1977 [15]      | 1/66/f            | posterior            | LM*/OR/HL       | 15 mm Diameter                      | Exc              | No rec           |
| Botha et al., 1978 [16]      | 1/15/f            | N/A                  | N/A             | N/A                                 | Exc              | Rec (malignant)  |
| Goldenberg et al., 1980 [17] | 1/20/f            | anterior             | OL/HL           | N/A                                 | S-Par            | No rec           |
| Dehner et al., 1980 [18]     | 1/74/m            | N/A                  | N/A             | 20 mm Diameter                      | Exc              | No FU            |
| Chen, 1982 [19]              | 1/27/m            | N/A                  | FB*/OR          | 10 mm Diameter                      | Exc              | No rec           |
| Hicks, 1983 [20]             | 1/44/m            | N/A                  | F*/P*/IF        | 10 mm Diameter                      | Exc              | No FU            |
| Tanaka et al., 1984 [21]     | 1/52/m            | posterior            | OB*             | 10 mm Diameter                      | En-Exc           | No rec           |
| Collins et al., 1989 [22]    | 1/55/f            | posterior            | HL              | 8 mm Diameter                       | Re-Exc           | No rec           |
| Suzuki et al., 1991 [23]     | 1/51/f            | anterior             | OR              | $9 \times 7 \times 6 \text{ mm}$    | Exc              | No rec           |
| Mansour et al., 1992 [24]    | 1/45/m<br>1/52/m  | superior<br>anterior | HL/TI<br>TI     | 15 mm Diameter<br>10 mm Diameter    | En-Exc<br>En-Exc | No rec<br>No rec |
| Tang et al., 1994 [25]       | 1/39/m            | posterior            | LM*/HL          | $20 \times 10 \times 10 \text{ mm}$ | Exc              | No rec           |
| Haraguchi et al., 1996 [26]  | 1/38/m            | anterior             | LM*             | $12 \times 8 \times 5 \text{ mm}$   | En-Exc           | No rec           |
| Gerber et al., 1999 [27]     | 1/43/m            | superior             | OL/HL           | 22 × 18 × 17 mm                     | En-Exc           | No rec           |
| Goh et al., 2001 [28]        | 1/12/f            | posterior            | N/A             | 30 mm Diameter                      | Exc              | Rec (malignant)  |

 Table 1. Cont.

| Author                         | Number/Age/Gender | EAC       | Symptoms     | Size                                | Therapy     | Relapse         |
|--------------------------------|-------------------|-----------|--------------|-------------------------------------|-------------|-----------------|
| Masumara et al., 2003 [29]     | 1/62/m            | N/A       | LM*, F*      | 12 mm Diameter                      | En-Exc      | No FU           |
| Thompsen et al., 2004 [30]     | 4/N/A             | N/A       | N/A          | N/A                                 | N/A         | N/A             |
| Koyuncu et al., 2005 [31]      | 1/58/f            | anterior  | HL/TI/IT     | $16 \times 8 \times 4 \text{ mm}$   | En-Exc      | No rec          |
| Kaushik et al., 2005 [32]      | 1/57/f            | posterior | OB*/HL       | $11 \times 10 \times 10 \text{ mm}$ | En-Exc      | No rec          |
| Karnwal et al., 2006 [33]      | 1/40/m            | posterior | LM*          | $15 \times 20 \times 17 \text{ mm}$ | Exc         | No FU           |
| Kuwabara et al., 2006 [34]     | 1/69/f            | posterior | LM*          | 9 mm Diameter                       | Re-Exc      | No rec          |
| Tsukahara et al., 2006 [35]    | 1/36/m            | posterior | HL/OL        | $18 \times 14 \times 21 \text{ mm}$ | Re-Exc      | No FU           |
| Granell et al., 2008 [36]      | 1/38/m            | inferior  | OR/HL        | $17 \times 11 \times 8 \text{ mm}$  | Exc         | No FU           |
| López Campos et al., 2008 [37] | 1/68/m            | N/A       | HL           | N/A                                 | Exc         | No rec          |
| Markou et al., 2008 [38]       | 1/60/f            | posterior | LM*/OL/TI/HL | N/A                                 | Mast/Re-Exc | No rec          |
| Ayers et al., 2010 [39]        | 1/32/f            | anterior  | LM*/OL       | N/A                                 | Tra-Exc     | No rec          |
| Chadha et al., 2011 [40]       | 1/37/f            | N/A       | OB*/OR/HL    | N/A                                 | Re-Exc      | No rec          |
| Kuo et al., 2011 [1]           | 1/N/A             | N/A       | N/A          | N/A                                 | Exc         | No FU           |
| Kanaan et al., 2011 [41]       | 1/23/f            | inferior  | F*/OL        | $10 \times 7 \times 7 \text{ mm}$   | Re-Exc      | No rec          |
| Vasileiadis et al., 2011 [42]  | 1/34/m            | posterior | LM*/HL       | 15 × 8 mm                           | Exc         | No rec          |
| Lee et al., 2012 [43]          | 1/40/f            | N/A       | N/A          | N/A                                 | Exc         | Rec (malignant) |
| Wadhara et al., 2013 [44]      | 1/25/m            | posterior | OB*/HL       | 12 mm Diameter                      | En-Exc      | No rec          |
| Maruyama et al., 2014 [45]     | 1/40/m            | posterior | HL/TI        | $18 \times 12 \times 12 \text{ mm}$ | En-/Re-Exc  | No rec          |
| Saito et al., 2014 [46]        | 1/40/m            | posterior | FB*/HL       | $23 \times 21 \times 18 \text{ mm}$ | Re-Exc      | No rec          |
| Jaber et al., 2015 [47]        | 1/55/m            | N/A       | OR/HL        | 10 mm Diameter                      | Re-Exc      | No rec          |
| Mohan et al., 2015 [48]        | 1/40/m            | N/A       | OL/HL        | 20 × 17 mm                          | N/A         | No rec          |
| Our case                       | 1/87/f            | posterior | A            | $13 \times 10 \times 6 \text{ mm}$  | End-Exc     | No rec          |

f: female; m: male; A: asymptomatic; D: dizziness; EAC: external ear canal; F\*: fullness; FB\*: foreign body sensation; FP: facial palsy; H: headache; HL: hearing loss; IF: infection; IT: itchiness; LM\*: lump/mass; N/A: not available; OB\*: obstruction/blocking; OL: otalgia; OR: otorrhea; P: pressure; TI: tinnitus; \*Ear sensations (lump/mass/obstruction/blocking/fullness/foreign body sensation), Biop: Biopsy; En-Exc: Endaural excision; Exc: Excision; Mast: Mastoidectomy; Rad: Radiation; Re-Exc: Retroauricular excision; S-Par: superficial parotidectomy with tumor exstirpation parapharyngeal; Tra-Exc: transcanalic excision; End-Exc: Endoscopic excision; No FU: No follow-up: No rec: No recurrence; Rec: Recurrence.

Medicina 2020, 56, 248 7 of 11

Tumors emerging from the ceruminal glands were first described in 1894 by Haug [50], and were previously referred to as *ceruminoma* in the literature, irrespective of their type [51]. Nowadays, ceruminous pleomorphic adenoma are recognized by the WHO as ceruminous adenoma. In total, only 2.4% of all tumors in the EAC are tumors of the ceruminal glands [52]. Squamous cell carcinomas in the area of the EAC occur much more frequently, although other tumors such as basal cell carcinoma and malignant melanoma may occur there too [53]. Immunohistochemical staining makes it possible to differentiate among these tumor pathologies, in addition to their clinical, radiological and histological properties [54]. Other benign lesions such as osteoma, exostosis, inflammatory polyps of the middle ear and EAC-cholesteatoma are further possible differential diagnoses [41].

An initial classification of the ceruminal gland tumors was proposed by Cankar and Crowley [11], and later by Welti et al. [55], into the following groups: (1) ceruminous adenoma, (2) pleomorphic adenoma, (3) ceruminous adenocarcinoma, and (4) adenoid-cystic carcinoma. This was later extended by Mansour et al. [24], as advocated today by the WHO (Table 2) [56]. After ceruminous syringocystadenoma papilliferum, ceruminous pleomorphic adenoma is the second rarest benign tumor of the ceruminal glands [30]. In addition, mixed tumors from adnexal structures in other skin areas can appear and are called chondroid syringoma [57]. The term "chondroid syringoma" can therefore be used synonymously with pleomorphic adenoma in the area of the EAC.

**Table 2.** Ceruminous neoplasms of the EAC according to the WHO classification [56].

| Ceruminous Neoplasms                       |                                     |  |  |  |
|--|-------------------------------------|--|--|--|
| Benign                                     | Malignant                           |  |  |  |
| Ceruminous adenoma                         | Ceruminous adenocarcinoma           |  |  |  |
| Ceruminous pleomorphic adenoma             | Ceruminous adenoid cystic carcinoma |  |  |  |
| Ceruminous syringocystadenoma papilliferum | Ceruminous mucoepidermoid carcinoma |  |  |  |

The histogenetical origin of pleomorphic adenoma in the EAC is controversial in the literature. In addition to an originating from ceruminal glands [22,31], an ectopic salivary gland tissue origin was discussed [19]. However, in contrast to ectopic salivary gland tissue in the middle ear [58], this evidence could never be proven for the EAC [39]. The ingrowth of a pleomorphic adenoma from the parotid gland into the EAC by the Foramen Huschke, invading the fallopian canal, cartilaginous fissures of Santorini and petrotympanic sutures are other possible routes [41,59]. Therefore, parotid gland origin should be always excluded using clinical exams and imaging studies.

The diagnosis of a pleomorphic adenoma can be confirmed by FNAC [27]. Benign and malignant forms can be distinguished using FNAC [28]. If FNAC is not diagnostic, incision biopsy is the method of choice [36]. Computed tomography imaging in these cases shows no bony erosion [36,37,44]. In magnetic resonance imaging, pleomorphic adenoma of the EAC have well-defined margins with hypointensity on T1-weighted images and hyperintensity on T2-weighted images, as in the parotid gland [29]. Due to the possible malignancy of every lesion in the EAC, excision with a complete histopathological exam should be carried out in each case [60].

In the present case, the diagnosis of a pleomorphic adenoma of the external auditory canal was delayed by the initially superficial and nonrepresentative biopsy. After a second biopsy of the growing mass, a ceruminous pleomorphic adenoma was identified, with ceruminous adenoid cystic carcinoma as the differential diagnosis. As adenoid-cystic carcinomas can feature genetic alterations in the *MYB* and *MYBL1* genes, in addition to typical perineural invasion [61,62], further molecular pathological analyses of the tissue were performed. Since no detection of fusion transcripts and no perineural invasion could be demonstrated, the diagnosis of a pleomorphic adenoma was assumed. Further development of detection methods for genetic alterations in adenoid cystic carcinoma and pleomorphic adenoma may increase the diagnostic reliability in such cases [63]. Furthermore, these genetic alterations might, in future, also serve as the basis for molecular targeted therapies in malignant cases.

Medicina 2020, 56, 248 8 of 11

Similar to the pleomorphic adenoma of the salivary glands, relapses may occur in the area of the EAC if resection is inadequate or if the tumor ruptures during surgery [41]. A local relapse 6 years after resection, which recurred within 1 year after irradiation, was described in 1967 by Batsakis [12]. The first malignant relapse with satellite nodules, cellular atypia and mitotic activity was described in 1978 by Botha et al. [16], and the first metastasizing pleomorphic adenoma of the EAC was described in 2001 by Goh et al. [28]. Even the development of an epithelial-myoepithelial carcinoma from a pleomorphic adenoma in the EAC has been described [43]. Furthermore, cases of metastatic pleomorphic adenoma without malignant transformation have been described in salivary glands [64], although there is no known occurrence of such a case in the area of the EAC so far. Therefore, we recommend complete excision according to the macroscopic aspect with subsequent resections in all directions in the same operation to ensure negative margins.

Sufficient surgical therapy with wide margins if possible should be performed with regular and long-term follow-ups [28], especially as recurrence is also possible after complete local excision. However, recurrence and malignancy rates need to be interpreted with caution, as they are widely variable and based on case reports only. Apart from the endaural and retroauricular approaches described above, our case reports the first endoscopic resection using a minimally invasive approach.

#### 4. Conclusions

Pleomorphic adenoma in the EAC is the second rarest ceruminal gland tumor after syringocystadenoma papilliferum. The tumor is benign and frequently occurs at the posterior wall of the EAC. Symptoms include hearing loss or ear sensations. In addition to a thorough clinical examination, confirmation using FNAC or biopsy, and a CT to determine the extent and exclude bone erosion are recommended. The treatment of small neoplasms of the EAC should comprise excisional biopsy. Due to possible recurrence and malignant transformation, appropriate safety margins are necessary. For the same reasons, long-term follow-up is recommended.

**Author Contributions:** All authors contributed to the design of the study and writing of the manuscript. S.B., L.A. and R.G. contributed equally to all aspects of the case report and literature review. M.S.D. performed the histological examination. S.B., M.S.D., M.D.C., R.G. and L.A. contributed to the manuscript and revisions. All authors approved the final version of the manuscript.

Funding: This research received no external funding.

Conflicts of Interest: The authors declare no conflict of interest.

### References

- 1. Kuo, Y.L.; Tu, T.Y.; Chang, C.F.; Li, W.Y.; Chang, S.Y.; Shiao, A.S.; Chu, P.Y.; Chan, K.T.; Tai, S.K.; Wang, Y.F.; et al. Extra-major salivary gland pleomorphic adenoma of the head and neck: A 10-year experience and review of the literature. *Eur. Arch. Oto-Rhino-Laryngol.* **2011**, *268*, 1035–1040. [CrossRef]
- Andreasen, S.; Therkildsen, M.H.; Bjørndal, K.; Homøe, P. Pleomorphic adenoma of the parotid gland 1985–2010: A Danish nationwide study of incidence, recurrence rate, and malignant transformation. *Head Neck* 2016, 38 (Suppl. S1), 1364–1369. [CrossRef]
- 3. Zbären, P.; Vander Poorten, V.; Witt, R.L.; Woolgar, J.A.; Shaha, A.R.; Triantafyllou, A.; Takes, R.P.; Rinaldo, A.; Ferlito, A. Pleomorphic adenoma of the parotid: Formal parotidectomy or limited surgery? *Am. J. Surg.* **2013**, 205, 109–118. [CrossRef]
- 4. Chen, W.; Fan, S.; Zhang, D. Endoscopically assisted extracapsular dissection of pleomorphic adenoma of the parotid gland through a postauricular sulcus approach in young patients. *Br. J. Oral Maxillofac. Surg.* **2017**, *55*, 400–403. [CrossRef] [PubMed]
- Mark, I.; Rothberg, M. Mixed tumor of skin of external auditory canal. AMA Arch. Otolaryngol. 1951, 53, 556–559. [CrossRef] [PubMed]
- 6. Dähn, J.; Anschuetz, L.; Konishi, M.; Sayles, M.; Caversaccio, M.; Dubach, P. Endoscopic Ear Surgery for External Auditory Canal Cholesteatoma. *Otol. Neurotol.* **2017**, *38*, 34–40. [CrossRef] [PubMed]
- 7. Fink, H. External auditory canal: Mixed tumor of salivary gland type. Brooklyn Hopsp. J. 1953, 11, 104.

Medicina **2020**, 56, 248 9 of 11

8. Nandi, S.P.; Shaw, H.J. Hidroadenoma of the external auditory meatus associated with facial palsy and chronic otitis media. *J. Laryngol. Otol.* **1961**, *75*, 992–996. [CrossRef]

- 9. Smith, H.W.; Duarte, I. Mixed Tumors of the External Auditory Canal. *Arch. Otolaryngol.* **1962**, *75*, 108–113. [CrossRef]
- 10. Tung, H.C.; Chung, T.L. Mixed tumor of the ceruminous glands. Chin. Med. J. (Engl.) 1963, 92, 605-608.
- 11. Cankar, V.; Crowley, H. Tumors of ceruminous glands: A clinicopathological study of 7 cases. *Cancer* **1964**, 17, 67–75. [CrossRef]
- 12. Batsakis, J.G.; Hardy, G.C.; Hishiyama, R.H. Ceruminous Gland Tumors. *Arch. Otolaryngol.* **1967**, *86*, 66–69. [CrossRef] [PubMed]
- 13. Nail, B.J. Mixed tumors in ectopic sites. Tex. Med. 1967, 63, 82–85. [PubMed]
- 14. Pahor, A.L.; O'Hara, M.D. Hidradenomata of the external auditory meatus (review of the literature and report of a pleomorphic adenoma). *J. Laryngol. Otol.* **1975**, *89*, 707–720. [CrossRef]
- 15. Baker, B.; DeBlanc, G. Pleomorphic adenoma of the external auditory canal. *Ear Nose Throat J.* **1977**, *56*, 81–83.
- 16. Botha, J.B.; Kahn, L.B. Aggressive chondroid syringoma. Report of a case in an unusual location and with local recurrence. *Arch. Dermatol.* **1978**, *114*, 954–955. [CrossRef]
- 17. Goldenberg, R.A.; Block, B.L. Pleomorphic Adenoma Manifesting as Aural Polyp: Report of a Case. *Arch. Otolaryngol.* **1980**, *106*, 440–441. [CrossRef]
- 18. Dehner, L.P.; Chen, K.T.K. Primary Tumors of the External and Middle Ear. *Arch. Otolaryngol.* **1980**, *106*, 13–19. [CrossRef]
- 19. Chen, K.T.K. Myoepithelioma of the external auditory canal. J. Laryngol. Otol. 1982, 96, 955–958. [CrossRef]
- 20. Hicks, G.W. Tumors arising from the glandular structures of the external auditory canal. *Laryngoscope* **1983**, 93, 2–3. [CrossRef]
- 21. Tanaka, T.; Saito, R.; Ishihara, M.; Ohmichi, T.; Ogura, Y. Glandular tumors of the external auditory canal. *Hiroshima J. Med. Sci.* **1984**, *33*, 17–22. [PubMed]
- 22. Collins, R.J.; Yu, H.C. Pleomorphic adenoma of the external auditory canal. An immunohistochemical and ultrastructural study. *Cancer* **1989**, *64*, 870–875. [CrossRef]
- 23. Suzuki, K.; Baba, S.; Miyamoto, N. Pleomorphic adenoma of the external auditory canal in Japan, with a case report. *Auris Nasus Larynx* **1991**, *18*, 271–279. [CrossRef]
- 24. Mansour, P.; George, M.K.; Pahor, A.L. Ceruminous gland tumours: A reappraisal. *J. Laryngol. Otol.* **1992**, 106, 727–732. [CrossRef] [PubMed]
- 25. Tang, X.; Tamura, Y.; Tsutsumi, Y. Mixed tumor of the external auditory canal. *Pathol. Int.* **1994**, *44*, 80–83. [CrossRef]
- 26. Haraguchi, H.; Hentona, H.; Tanaka, H.; Komatuzaki, A. Pleomorphic adenoma of the external auditory canal: A Case Report and Review of the Literature. *J. Laryngol. Otol.* **1996**, *110*, 52–56. [CrossRef]
- 27. Gerber, C.; Zimmer, G.; Linder, T.; Schuknecht, B.; Betts, D.R.; Walter, R. Primary Pleomorphic Adenoma of the External Auditory Canal Diagnosed by Fine Needle Aspiration Cytology. *Acta Cytol.* **1999**, 43, 489–491. [CrossRef]
- 28. Goh, S.G.N.; Chuah, K.L.; Tan, P.H.; Tan, N.G. Role of FNAC in metastasizing malignant mixed tumor of the external auditory canal: A case report. *Acta Cytol.* **2003**, *47*, 65–70. [CrossRef]
- Masumura, C.; Horii, A.; Mishiro, Y.; Inohara, H.; Kitahara, T.; Takashima, S.; Kubo, T. Magnetic resonance imaging of pleomorphic adenoma arising from the external auditory canal. *J. Laryngol. Otol.* 2003, 117, 908–909. [CrossRef]
- 30. Thompson, L.D.R.; Nelson, B.L.; Barnes, E.L. Ceruminous Adenomas. *Am. J. Surg. Pathol.* **2004**, *28*, 308–318. [CrossRef]
- 31. Koyuncu, M.; Karagöz, F.; Kiliaçarslan, H. Pleomorphic adenoma of the external auditory canal. *Eur. Arch. Oto-Rhino-Laryngol.* **2005**, *262*, 969–971. [CrossRef] [PubMed]
- 32. Kaushik, V.; Bhalla, R.K.; Nicholson, C.; De Carpentier, J.P. The chondroid syringoma: Report of a case arising from the external auditory canal. *Eur. Arch. Oto-Rhino-Laryngol.* **2005**, 262, 868–870. [CrossRef]
- 33. Karnwal, A.; Pakalapati, S.; Tzifa, K.; Raut, V. Chondroid syringoma of the external ear canal presenting as a cyst. *Kulak Burun Bogaz Ihtis Derg.* **2006**, *16*, 80–82.
- 34. Kuwabara, H.; Haginomori, S.I.; Takamaki, A.; Ito, K.; Takenaka, H.; Kurisu, Y.; Tsuji, M.; Mori, H. Lipomatous pleomorphic adenoma of the ceruminous gland. *Pathol. Int.* **2006**, *56*, 51–53. [CrossRef]

35. Tsukahara, K.; Suzuki, M.; Tokashiki, R.; Motohashi, R.; Iwaya, K. Pleomorphic adenoma of the external auditory canal complicated by hearing loss secondary to chronic otitis media. *Auris Nasus Larynx* **2006**, *33*, 183–186. [CrossRef]

- 36. Granell, J.; Puig, A.; Furio, V. Ceruminous Pleomorphic Adenoma: A Comprehensive Clinicopathologic Report. *Mediterr. J. Otol.* **2008**, *4*, 38–42.
- 37. López Campos, D.; Campos Bañales, M.E.; López Aguado, D. Primary Pleomorphic Adenoma (Chondroid Syringoma) of the External Auditory Canal. Case Report and Literature Review. *Acta Otorrinolaringol. Esp.* **2008**, *59*, 252–253. [CrossRef]
- 38. Markou, K.; Karasmanis, I.; Vlachtsis, K.; Petridis, D.; Nikolaou, A.; Vital, V. Primary pleomorphic adenoma of the external ear canal. Report of a case and literature review. *Am. J. Otolaryngol.-Head Neck Med. Surg.* **2008**, 29, 142–146. [CrossRef] [PubMed]
- 39. Ayers, L.S.; DePasquale, K.; Marlowe, F.I.; Ghaderi, M. Pleomorphic adenoma of the external auditory canal: A case report and review of the literature. *Ear Nose Throat J.* **2010**, *89*, 11–14.
- 40. Chadha, S.; Pannu, K.K.; Gill, K.S. Pleomorphic adenoma of external auditory canal. *Indian J. Otolaryngol. Head Neck Surg.* **2011**, *63*, 61–63. [CrossRef]
- 41. Kanaan, A.A.; Zaytoun, G.M. Pleomorphic adenoma of the external auditory canal: Recurrence of a parotid gland primary. *Otol. Neurotol.* **2011**, *32*, 1320–1321. [CrossRef] [PubMed]
- 42. Vasileiadis, I.; Kapetanakis, S.; Petousis, A.; Karakostas, E.; Simantirakis, C. Rapidly growing chondroid syringoma of the external auditory canal: Report of a rare case. *Case Rep. Med.* **2011**, 2011, 589680. [CrossRef] [PubMed]
- 43. Lee, J.W.; Myung, N.H.; Suh, M.W. Epithelial-myoepithelial carcinoma of external auditory canal evolving from pleomorphic adenoma. *Korean J. Audiol.* **2012**, *16*, 148–151. [CrossRef] [PubMed]
- 44. Wadhera, R.; Kalra, V.; Gulati, S.P.; Ghai, A.; Kumar, S. Primary pleomorphic adenoma of external auditory canal. *Ind. Med. Gaz.* **2013**, *63*, 242–244.
- 45. Maruyama, A.; Tokumaru, T.; Kitamura, K. Pleomorphic adenoma presenting with conductive hearing loss in the ear canal: A case report and review of the literature. *J. Med. Case Rep.* **2014**, *8*, 178. [CrossRef]
- 46. Saito, C.; Kanazawa, T.; Yamaguchi, T.; Nakamura, K.; Ichimura, K. Primary Pleomorphic Adenoma of the External Auditory Canal: A Case Report and Review of the Literature. *Case Rep. Otolaryngol.* **2014**, 2014, 975151. [CrossRef]
- 47. Jaber, S.; Rudic, M.; Keogh, I.J. Pleomorphic Adenoma of the External Auditory Canal: A Rare Presentation. *Case Rep. Otolaryngol.* **2015**, 2015, 1–3. [CrossRef]
- 48. Mohan, A.; Kumar, R.; Thakral, R.K. Pleomorphic Adenoma and Histologically Analogous Tumors of Usual and Unusual Sites: An Eight Year Experience in Muzaffarnagar Region. *Indian J. Pathol. Oncol.* **2015**, 2, 121. [CrossRef]
- 49. Alicandri-Ciufelli, M.; Molinari, G.; Beckmann, S.; Caversaccio, M.; Presutti, L.; Anschuetz, L. Epinephrine Use in Endoscopic Ear Surgery: Quantitative Safety Assessment. *ORL* **2020**, *82*, 1–7. [CrossRef]
- 50. Haug, R. Beitraege zur Klinik and mikroskopischen Anatomie der Neubildungen des aeusseren und mittleren Ohres. *Arch. Ohrenheilkd.* **1894**, *36*, 170. [CrossRef]
- 51. Mills, R.G.; Douglas-Jones, T.; Williams, R.G. 'Ceruminoma'-a defunct diagnosis. *J. Laryngol. Otol.* **1995**, *109*, 180–188. [CrossRef]
- 52. Crain, N.; Nelson, B.L.; Barnes, E.L.; Thompson, L.D.R. Ceruminous gland carcinomas: A clinicopathologic and immunophenotypic study of 17 cases. *Head Neck Pathol.* **2009**, *3*, 1–17.
- 53. Conley, J.; Schuller, D.E. Malignancies of the ear. Laryngoscope 1976, 86, 1147–1163. [CrossRef]
- 54. Nagarajan, P. Ceruminous Neoplasms of the Ear. Head Neck Pathol. 2018, 12, 350–361. [CrossRef]
- 55. Wetli, C.V.; Pardo, V.; Millard, M.; Gerston, K. Tumors of ceruminous glands. *Cancer* **1972**, 29, 1169–1178. [CrossRef]
- 56. El-Naggar, A.K.; Chan, J.K.C.; Grandis, J.R.; Takata, T.; Slootweg, P.J. WHO Classification of Head and Neck Tumours, 4th ed.; IARC Press: Lyon, France, 2017; pp. 263–265.
- 57. Hirsch, P.; Helwig, E.B. Chondroid syringoma. Mixed tumor of skin, salivary gland type. *Arch. Dermatol.* **1961**, *84*, 835–847. [CrossRef] [PubMed]
- 58. Saeger, K.L.; Gruskin, P.; Carberry, J.N. Salivary gland choristoma of the middle ear. *Arch. Pathol. Lab Med.* **1982**, *106*, 39–40. [PubMed]

59. Rabinov, C.R.; Alavi, S.; Canalis, R.F.; Lee, E.J. Recurrent pleomorphic adenoma of the parotid gland involving the osseous external auditory canal. With a note on the foramen of Huschke. *Ann. Otol. Rhinol. Laryngol.* **1997**, *106 Pt 1*, 589–593. [CrossRef]

- 60. Friedmann, I. Pathological lesions of the external auditory meatus: A review. *J. R. Soc. Med.* **1990**, *83*, 34–37. [CrossRef]
- 61. Persson, M.; Andrén, Y.; Moskaluk, C.A.; Frierson, H.F., Jr.; Cooke, S.L.; Futreal, P.A.; Kling, T.; Nelander, S.; Nordkvist, A.; Persson, F.; et al. Clinically significant copy number alterations and complex rearrangements of MYB and NFIB in head and neck adenoid cystic carcinoma. *Genes Chromosom. Cancer* **2012**, *51*, 805–817. [CrossRef]
- 62. Mitani, Y.; Liu, B.; Rao, P.H.; Borra, V.J.; Zafereo, M.; Weber, R.S.; Kies, M.; Lozano, G.; Futreal, P.A.; Caulin, C.; et al. Novel MYBL1 Gene Rearrangements with Recurrent MYBL1-NFIB Fusions in Salivary Adenoid Cystic Carcinomas Lacking t(6;9) Translocations. *Clin. Cancer Res.* **2016**, 22, 725–733. [CrossRef] [PubMed]
- 63. Togashi, Y.; Dobashi, A.; Sakata, S.; Sato, Y.; Baba, S.; Seto, A.; Mitani, H.; Kawabata, K.; Takeuchi, K. MYB and MYBL1 in adenoid cystic carcinoma: Diversity in the mode of genomic rearrangement and transcripts. *Mod. Pathol.* **2018**, *31*, 934–946. [CrossRef] [PubMed]
- 64. Knight, J.; Ratnasingham, K. Metastasising pleomorphic adenoma: Systematic review. *Int. J. Surg.* **2015**, *19*, 137–145. [CrossRef] [PubMed]



© 2020 by the authors. Licensee MDPI, Basel, Switzerland. This article is an open access article distributed under the terms and conditions of the Creative Commons Attribution (CC BY) license (http://creativecommons.org/licenses/by/4.0/).